

# IMPACTION INCISIVE CENTRALE SUPERIEURE APRES CHUTE

ARC EGRESSION

DENT IMPACTEE ET FRACTUREE APRES CHUTE



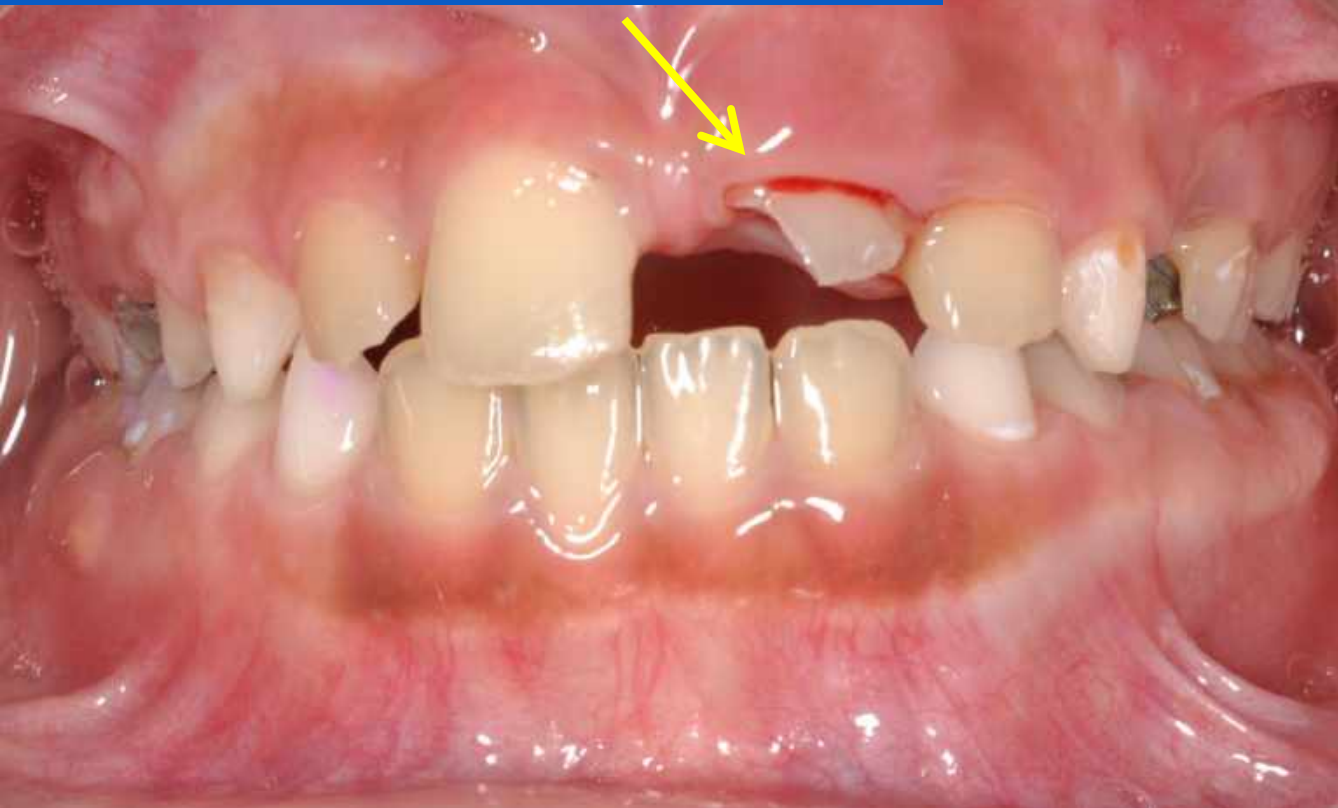

ARC EGRESSION



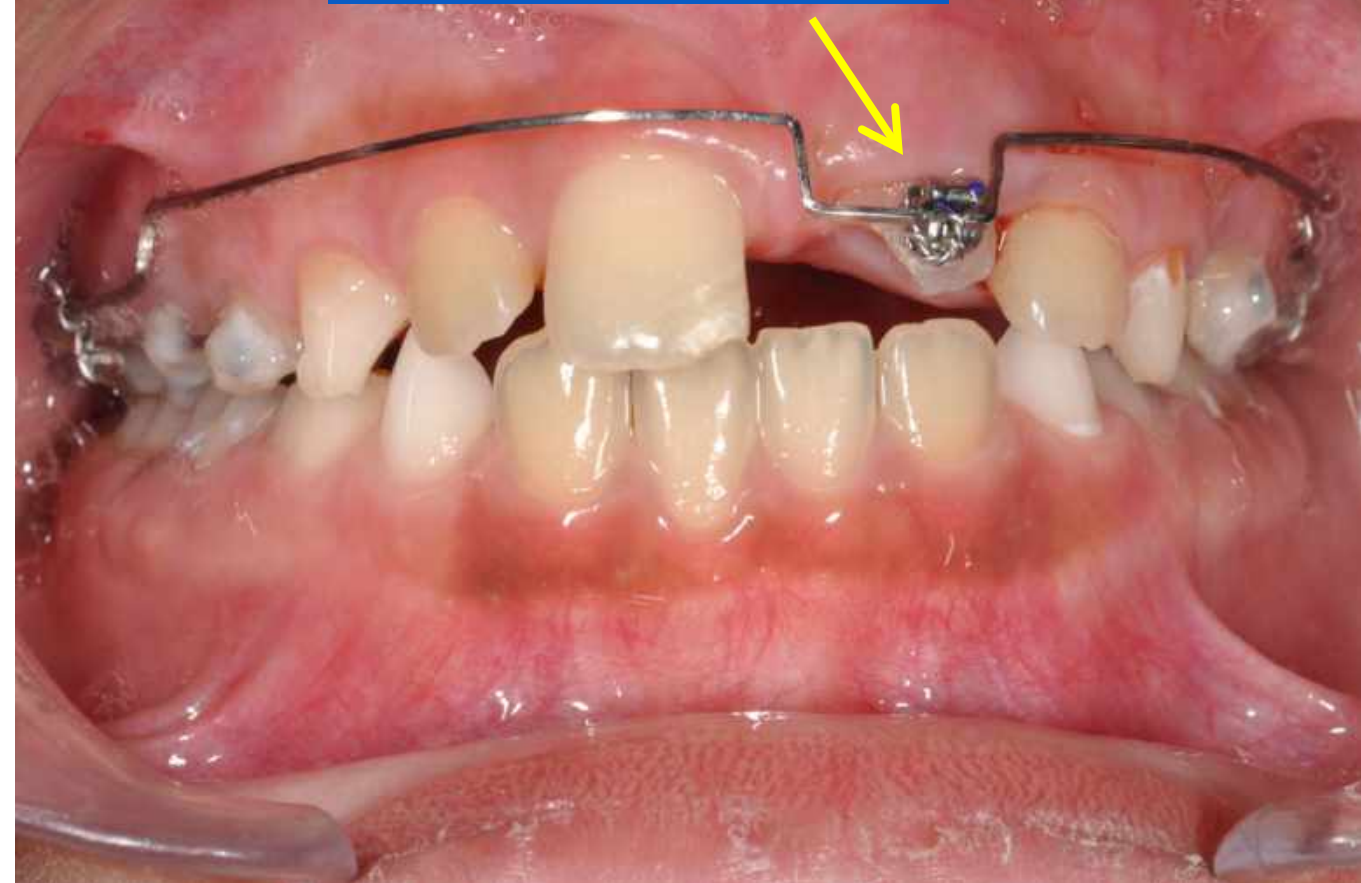

EGRESSION DE L'INCISIVE IMPACTEE



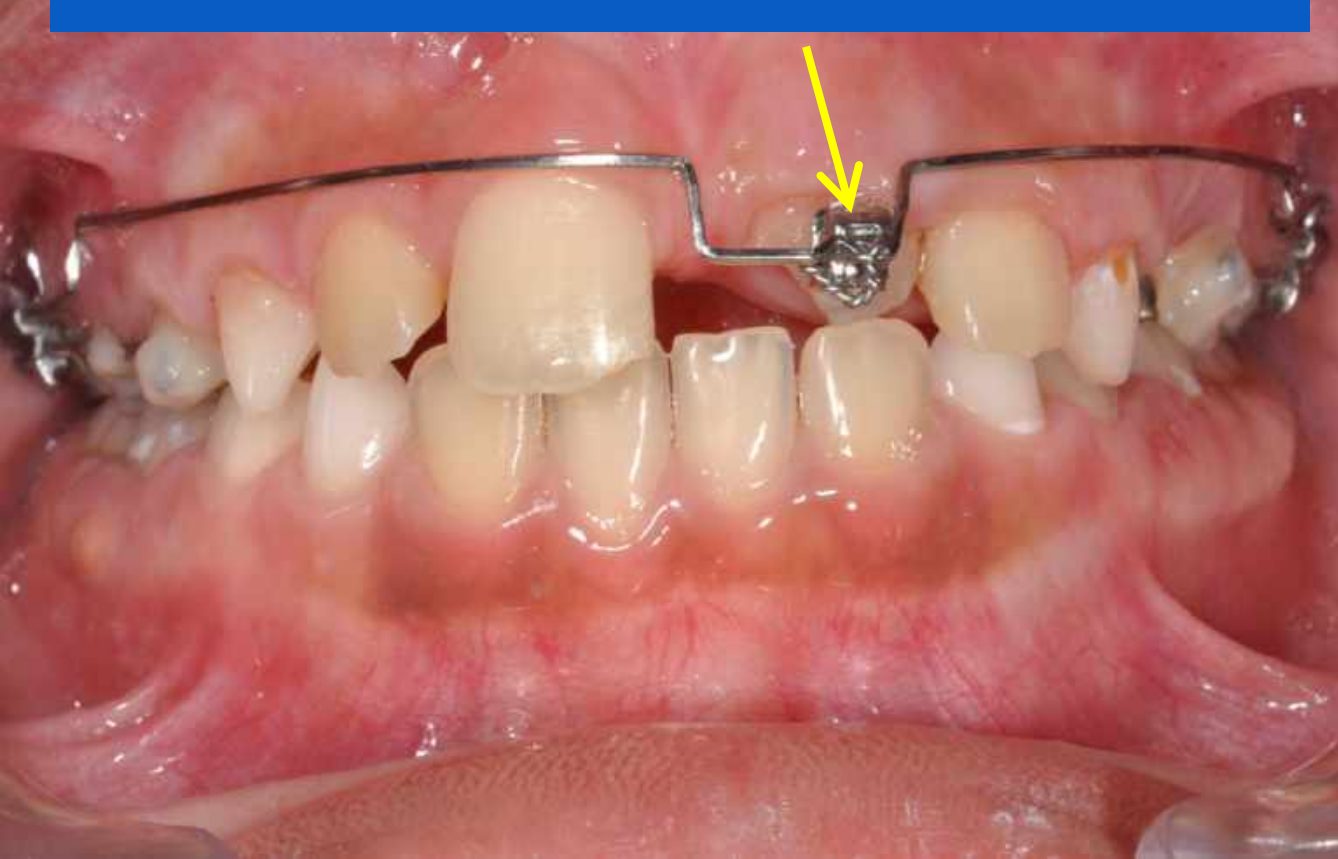

INCISIVE IMPACTEE REMISE EN PLACE











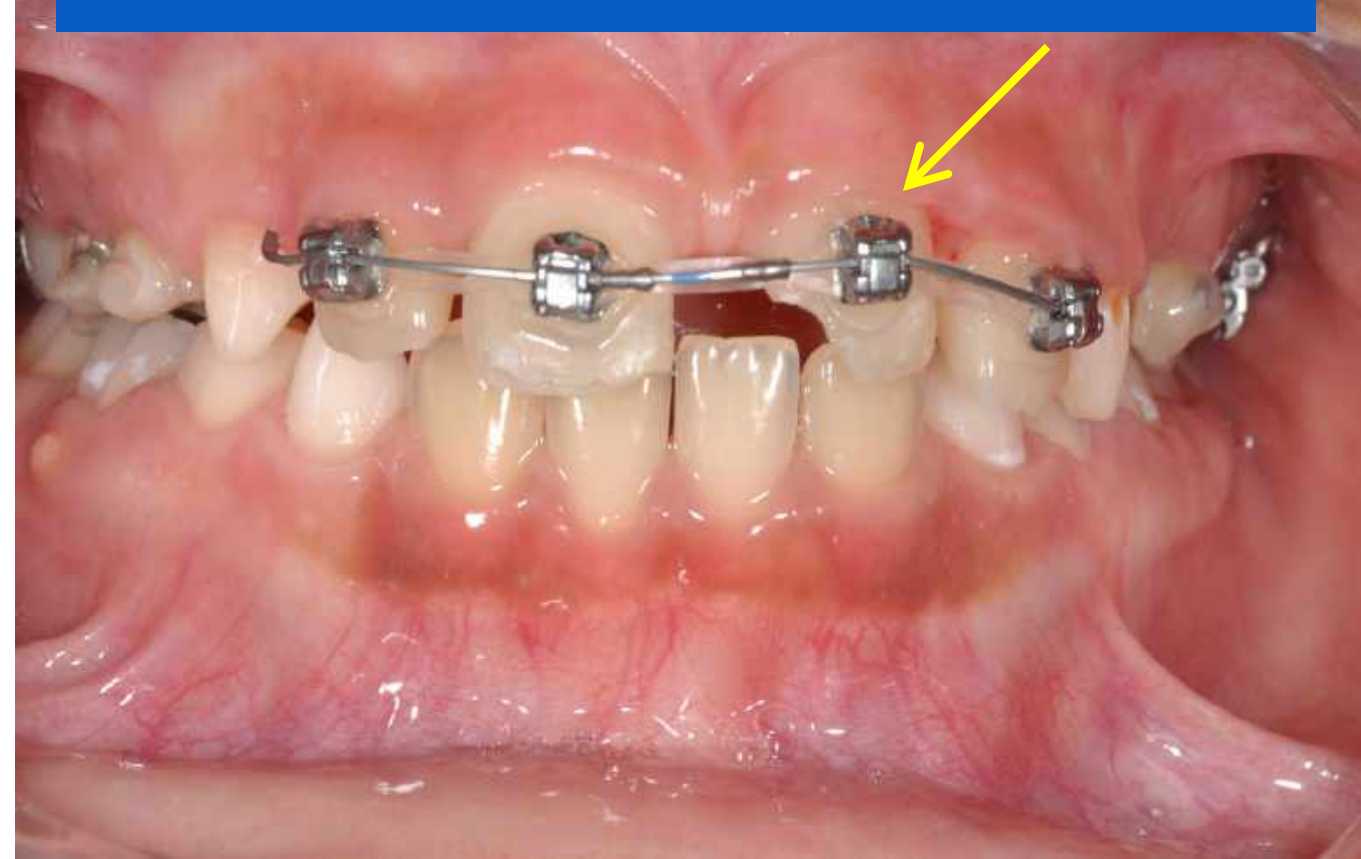

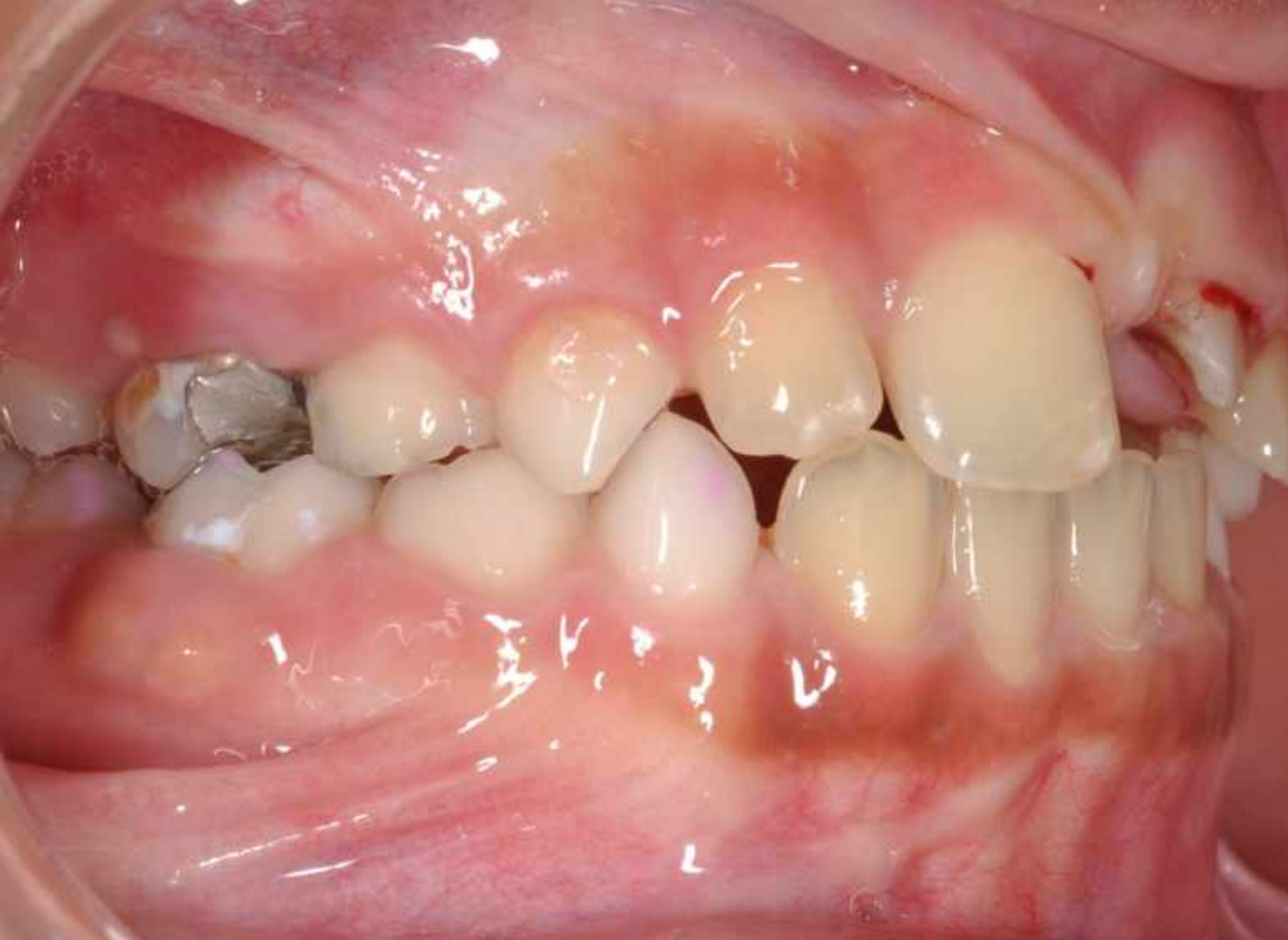

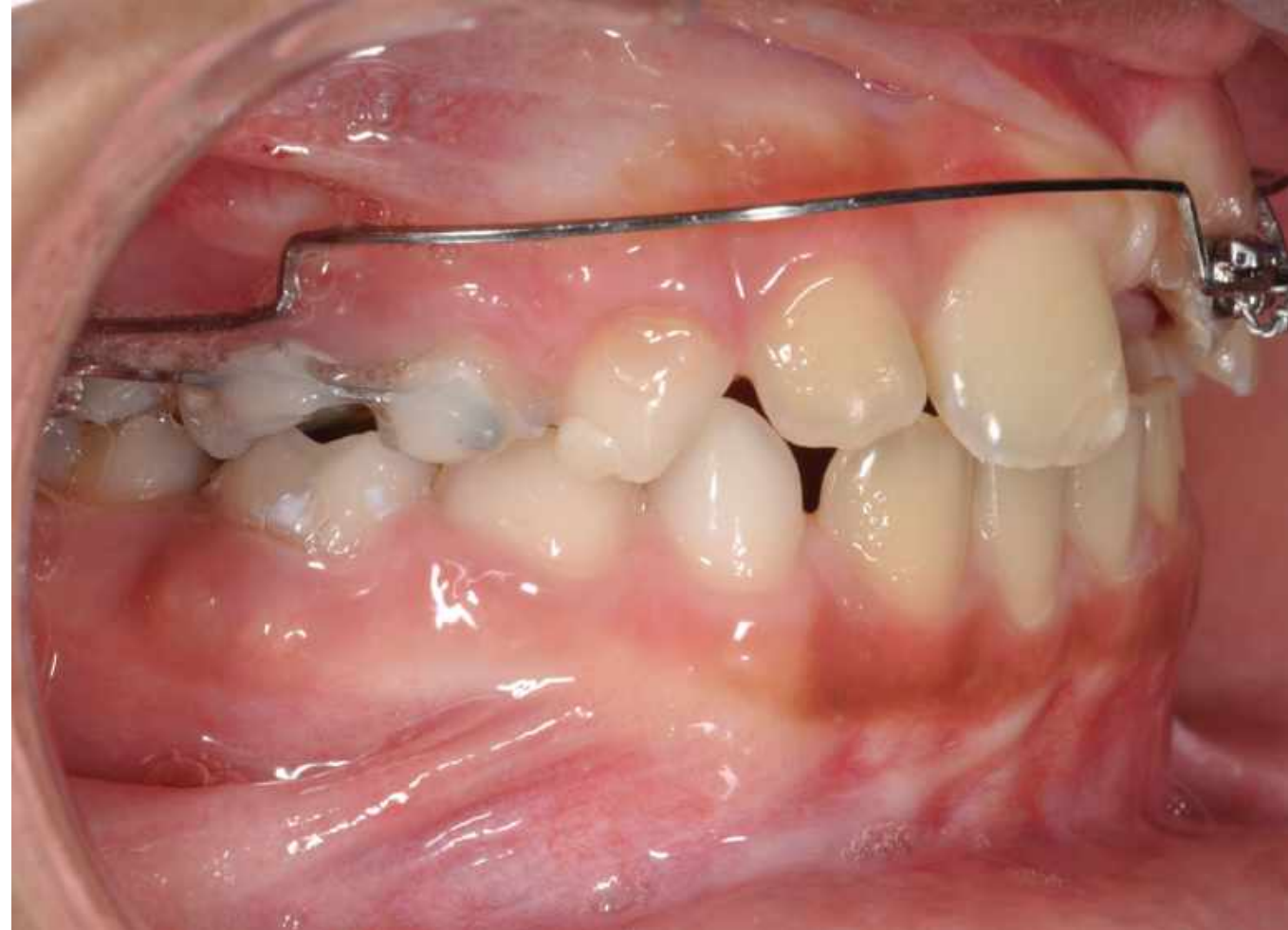

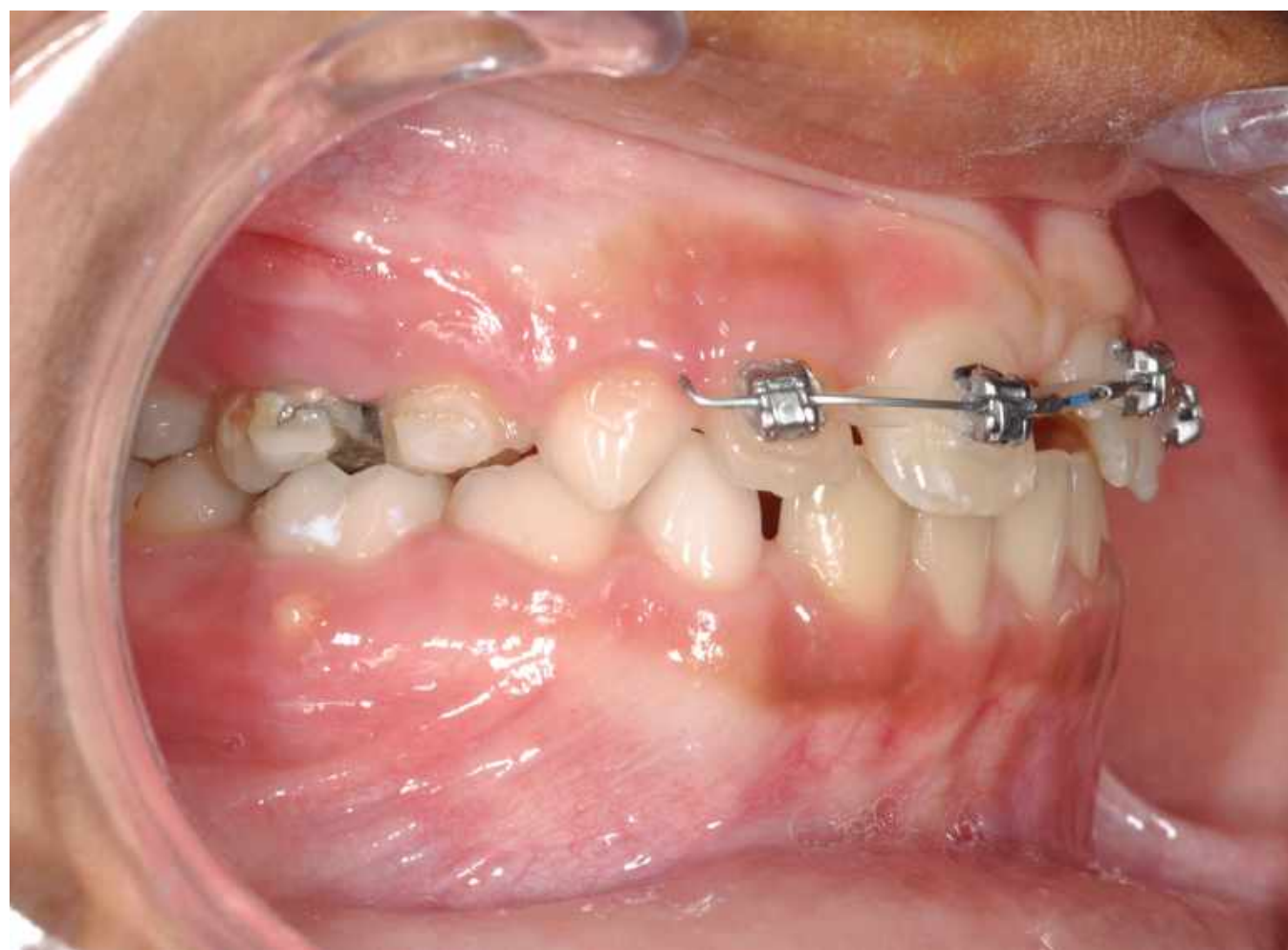

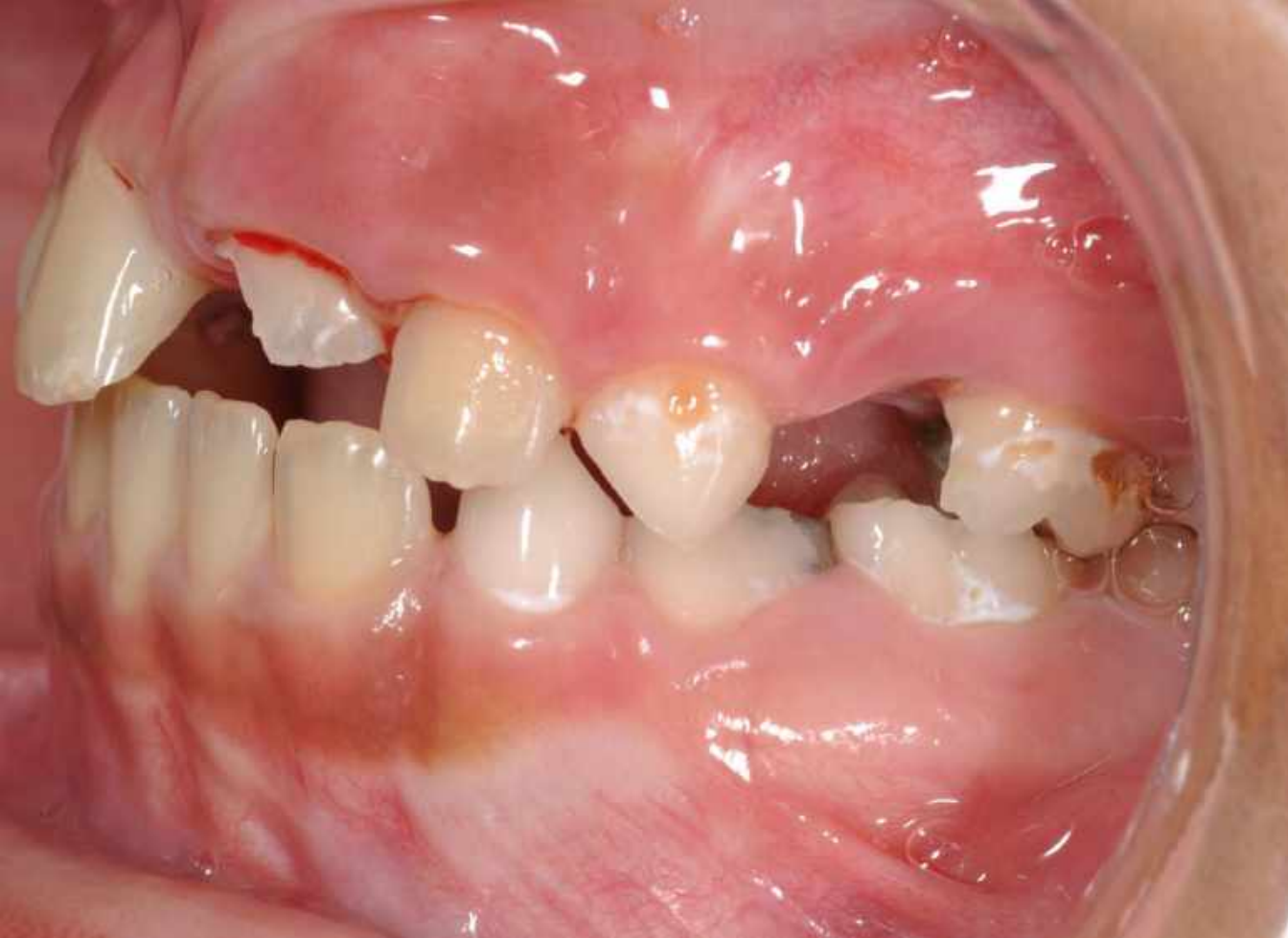

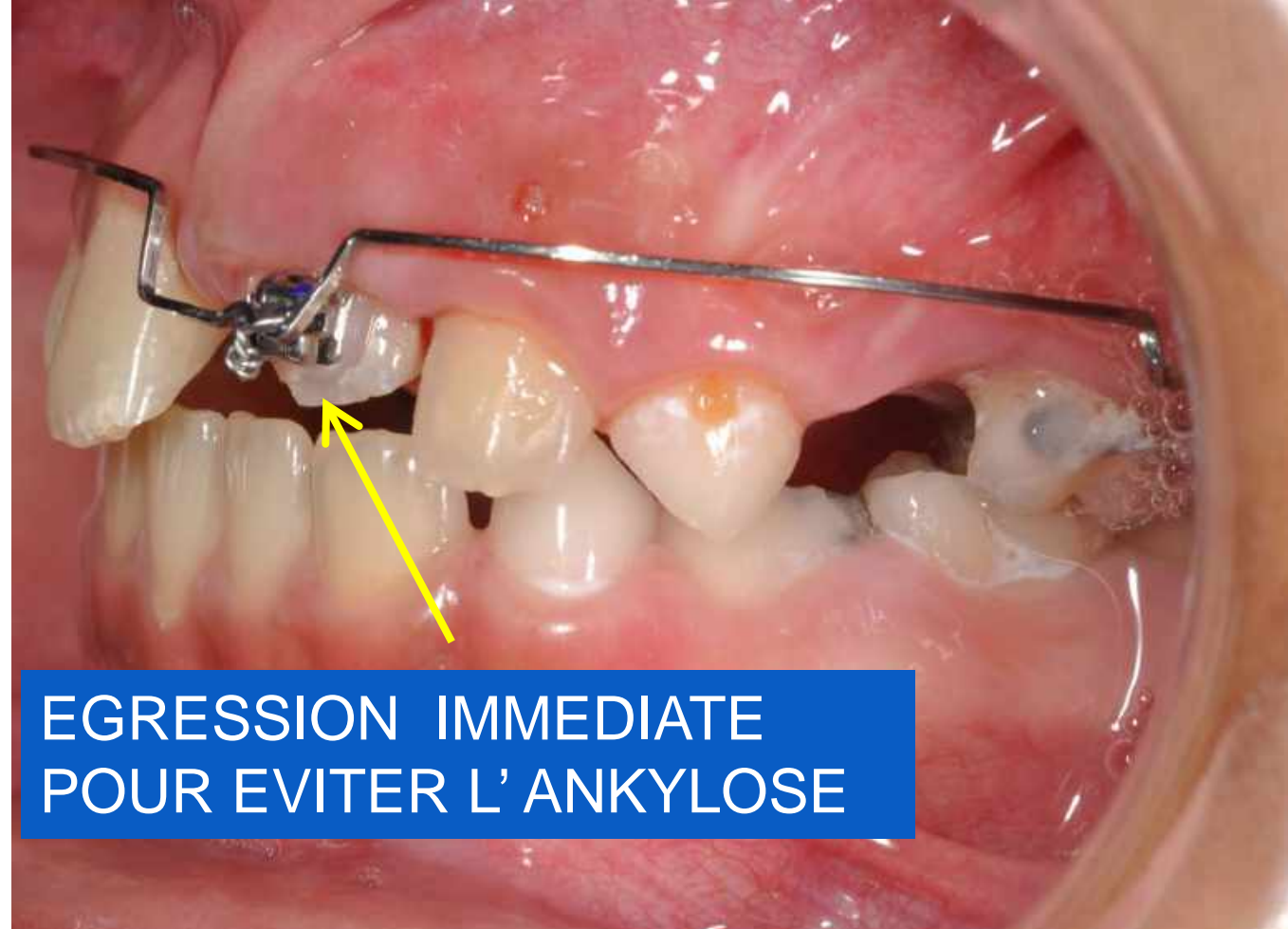

EGRESSION IMMEDIATE  
POUR EVITER L'ANKYLOSE





