

Encombrement Dentaire et Inversion Articulé



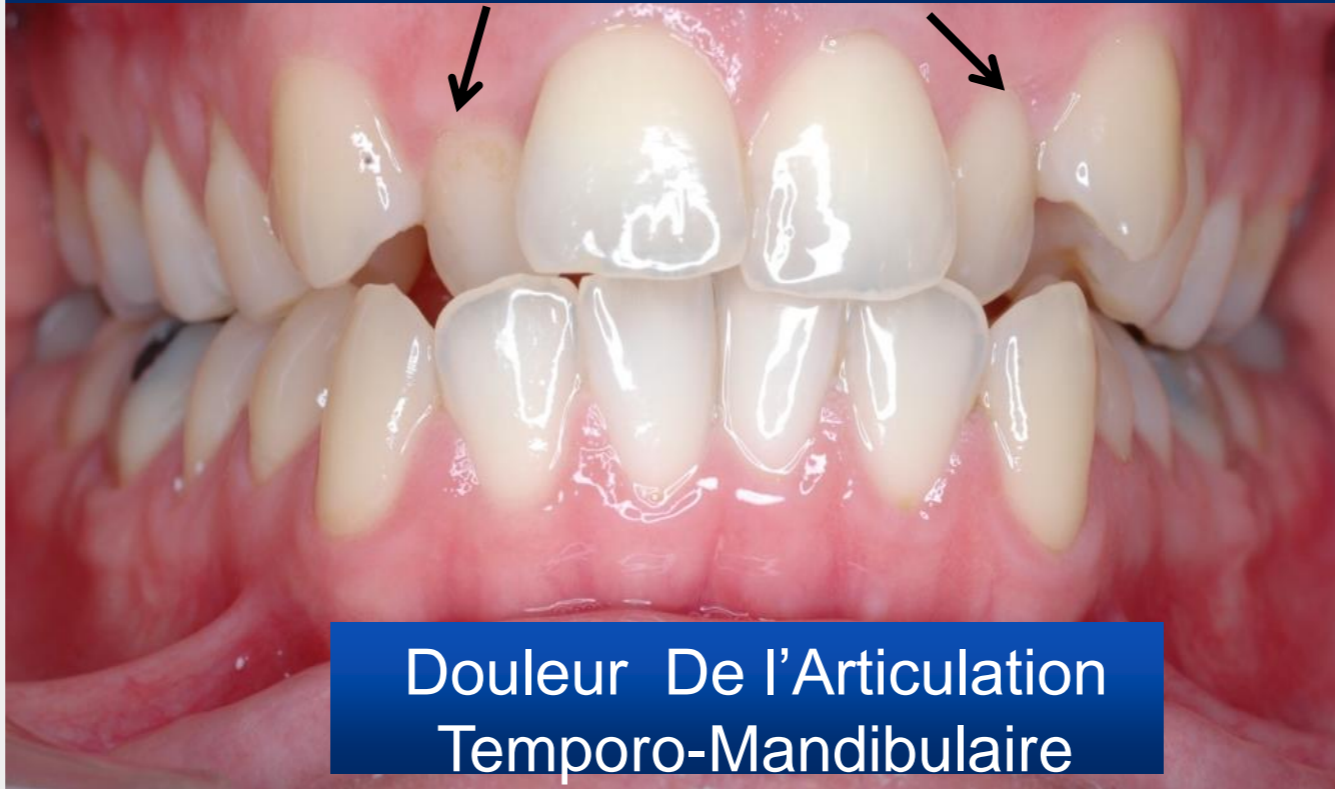

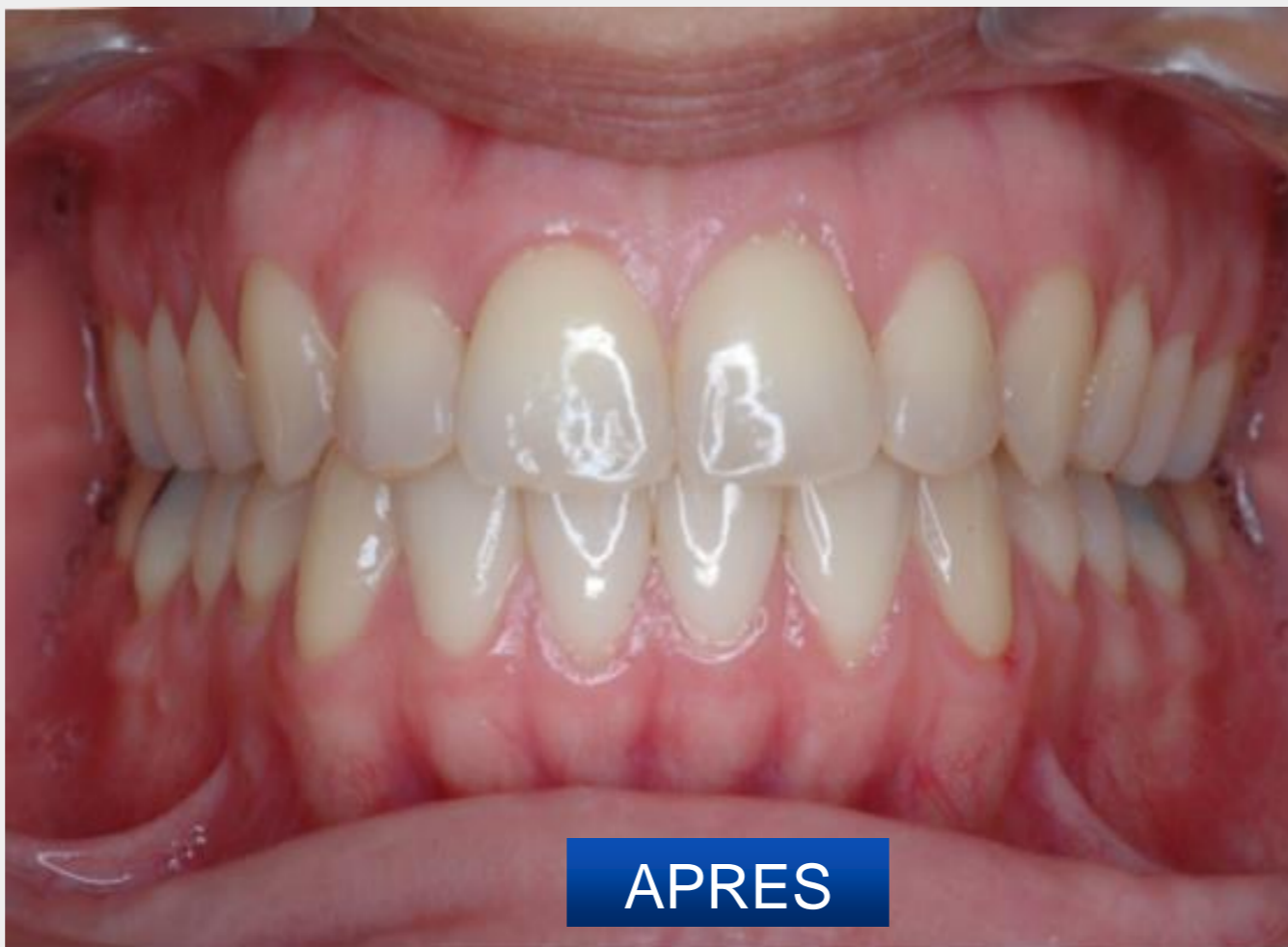

- **TRAITEMENT LINGUAL ADULTE**
- **Encombrement Dentaire**
- **Inversion Articulé Niveau Incisives Latérales.**
- **Céphalée, Douleurs Articulaires De La Mâchoire**
- **Traitement Sans Extraction Après Gouttière Pour Repositionner les Ménisques.**

Incisives Latérales En Arrière



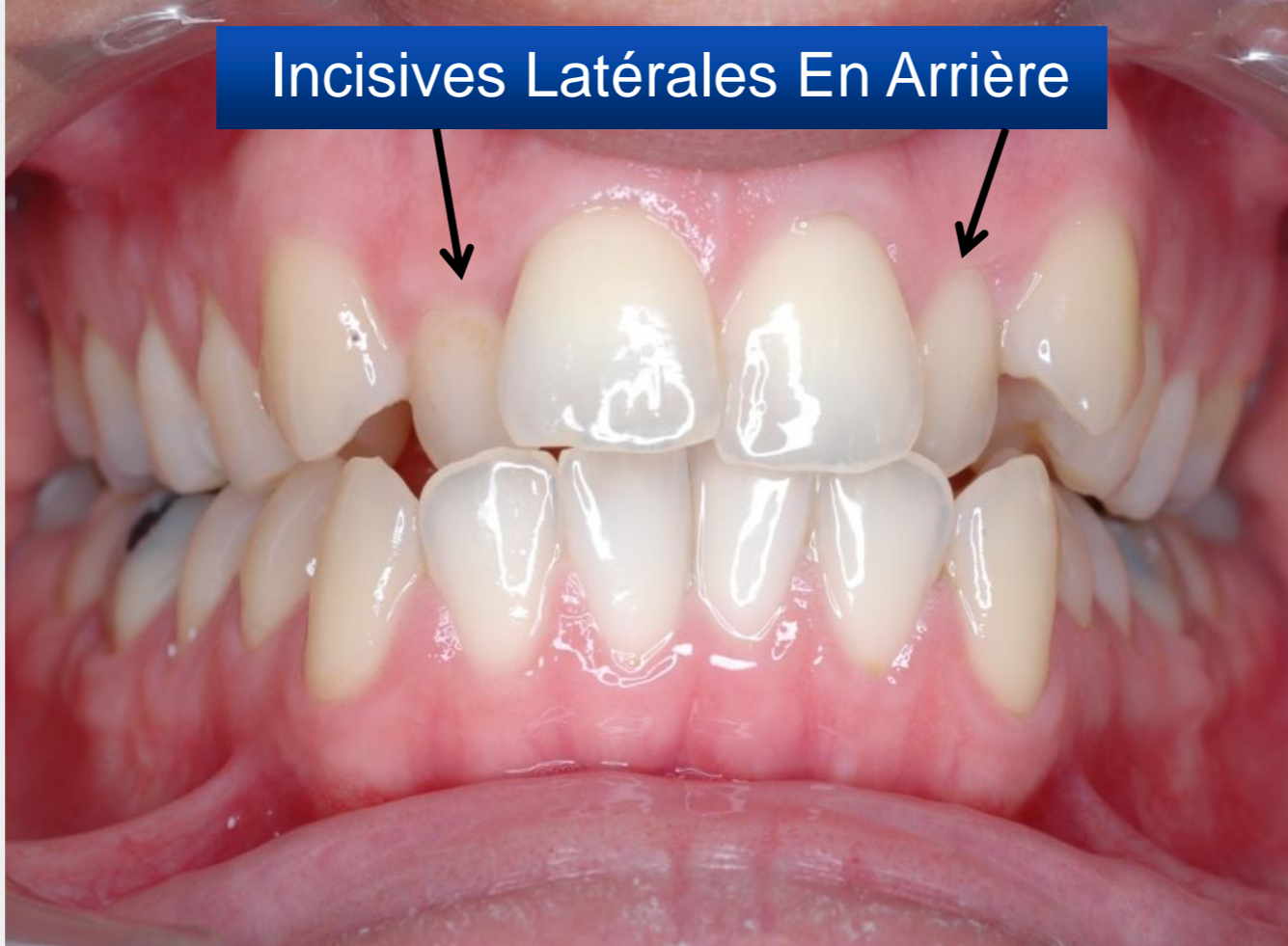

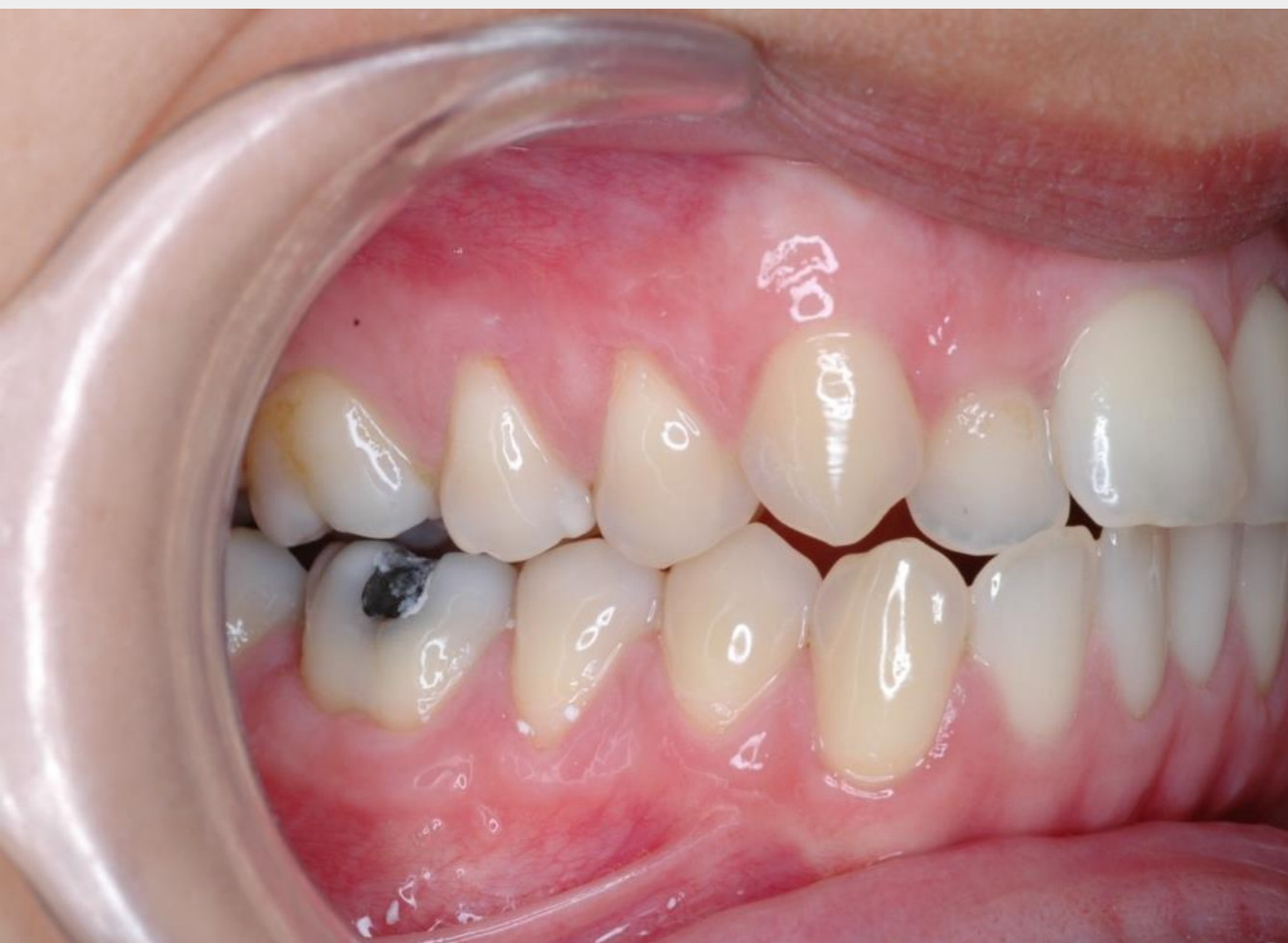

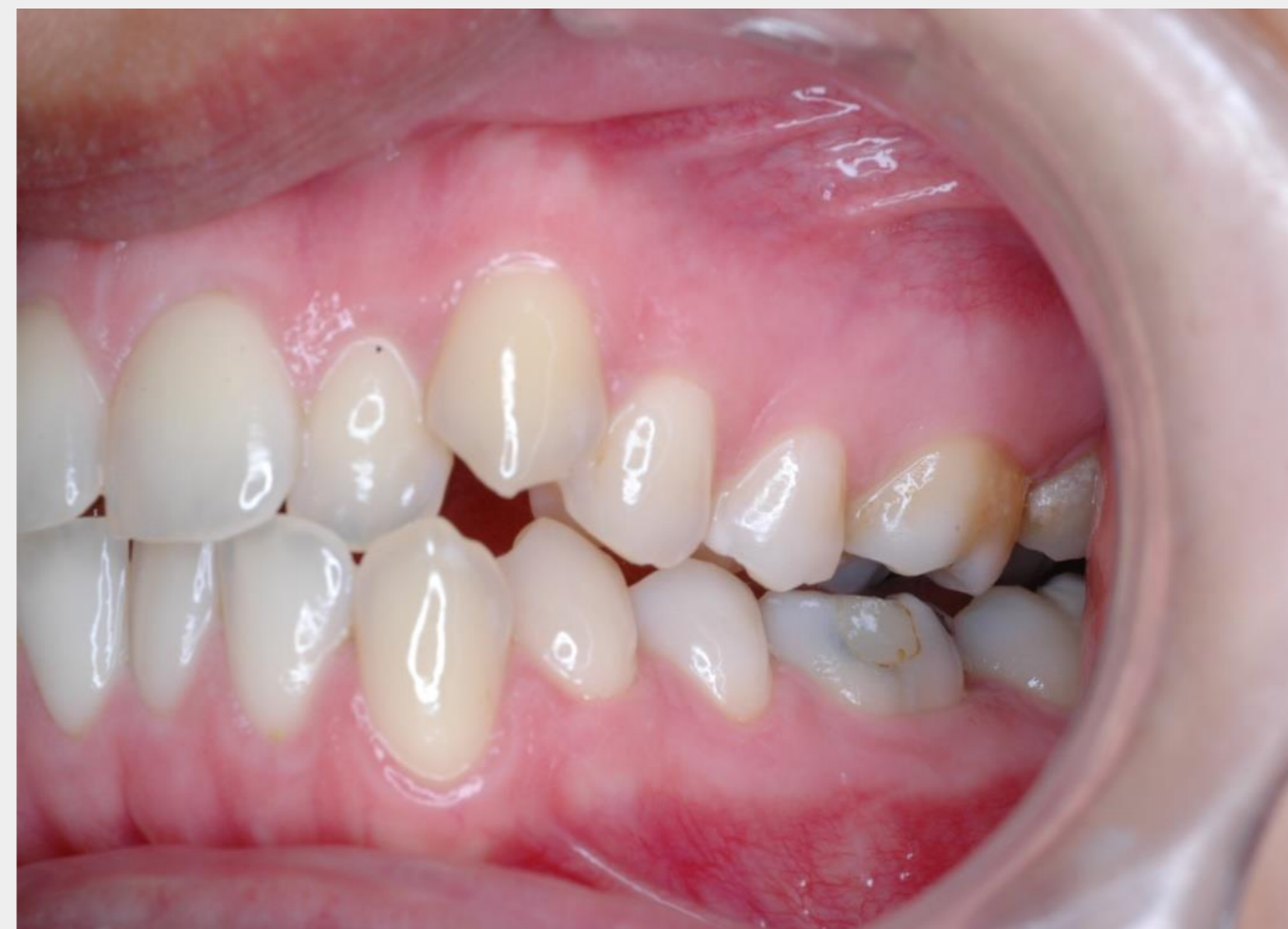

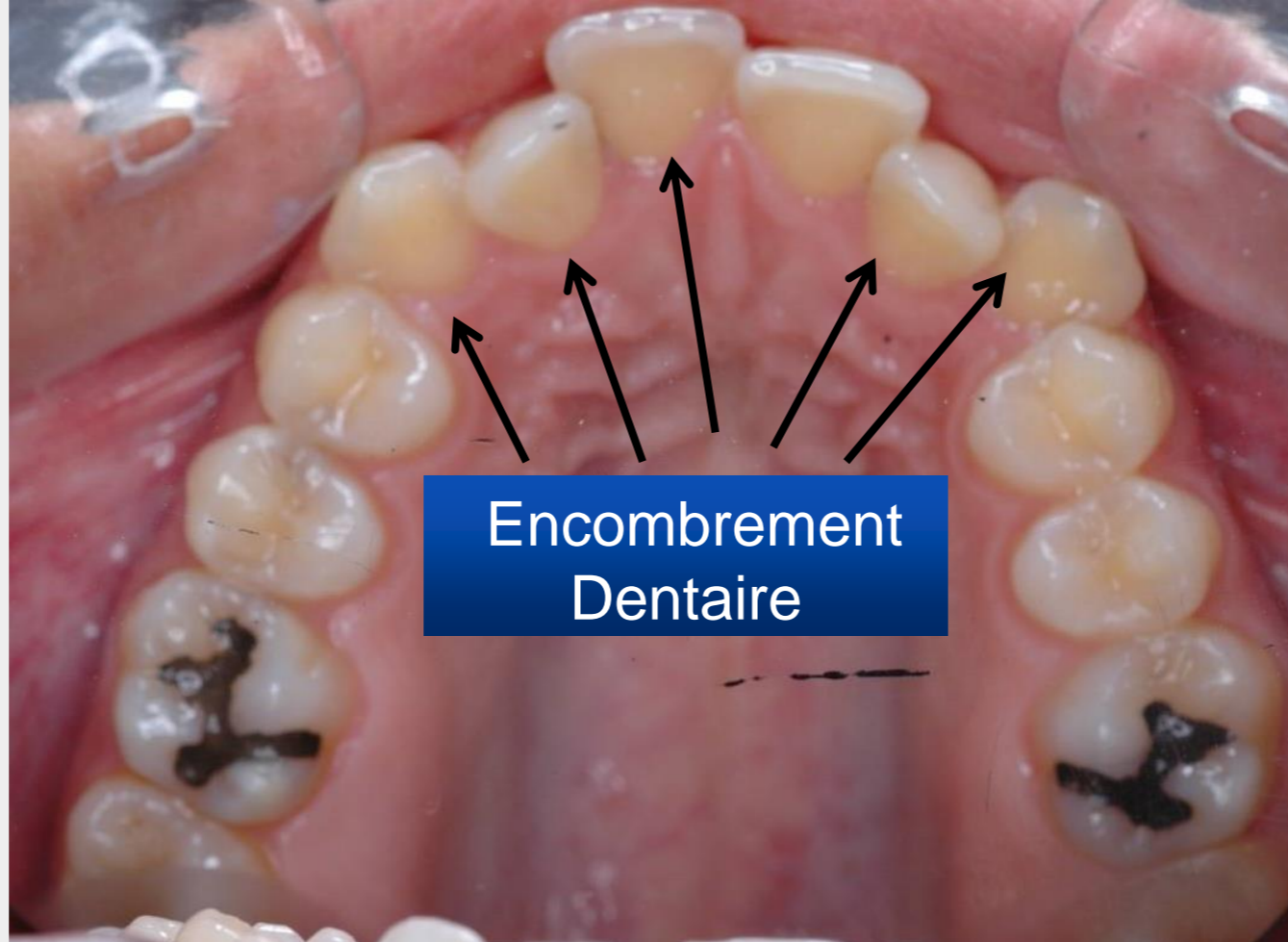

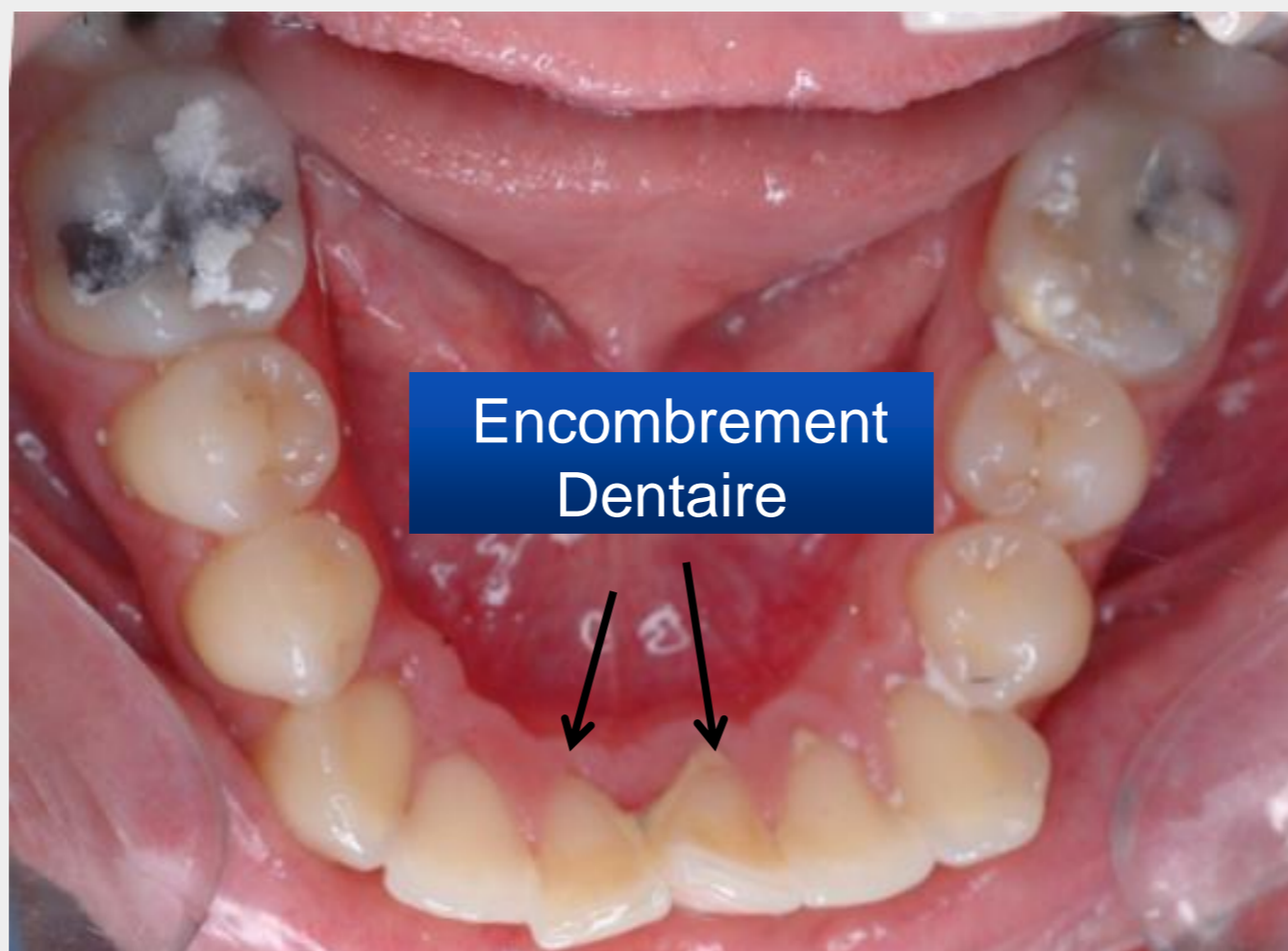

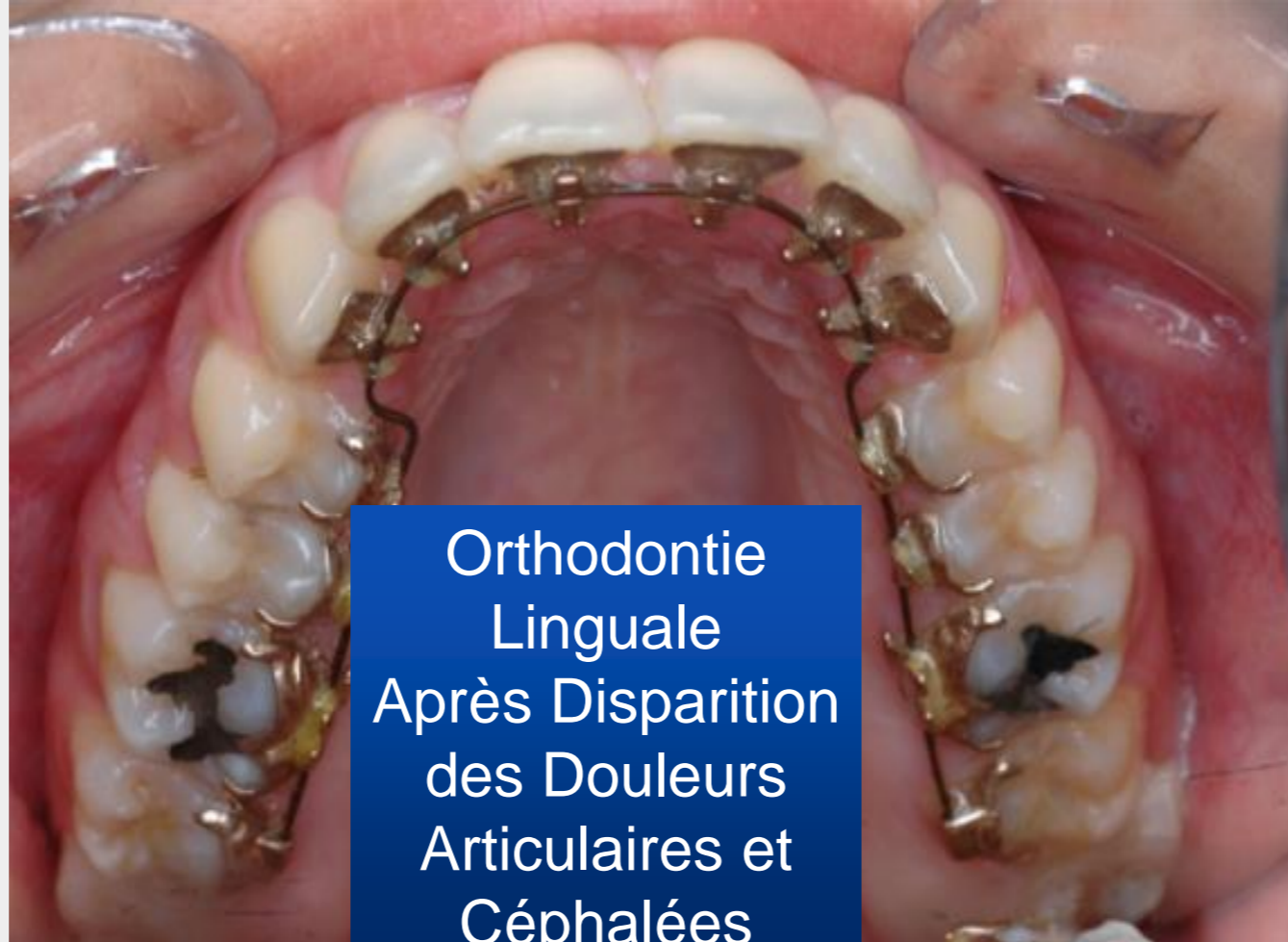

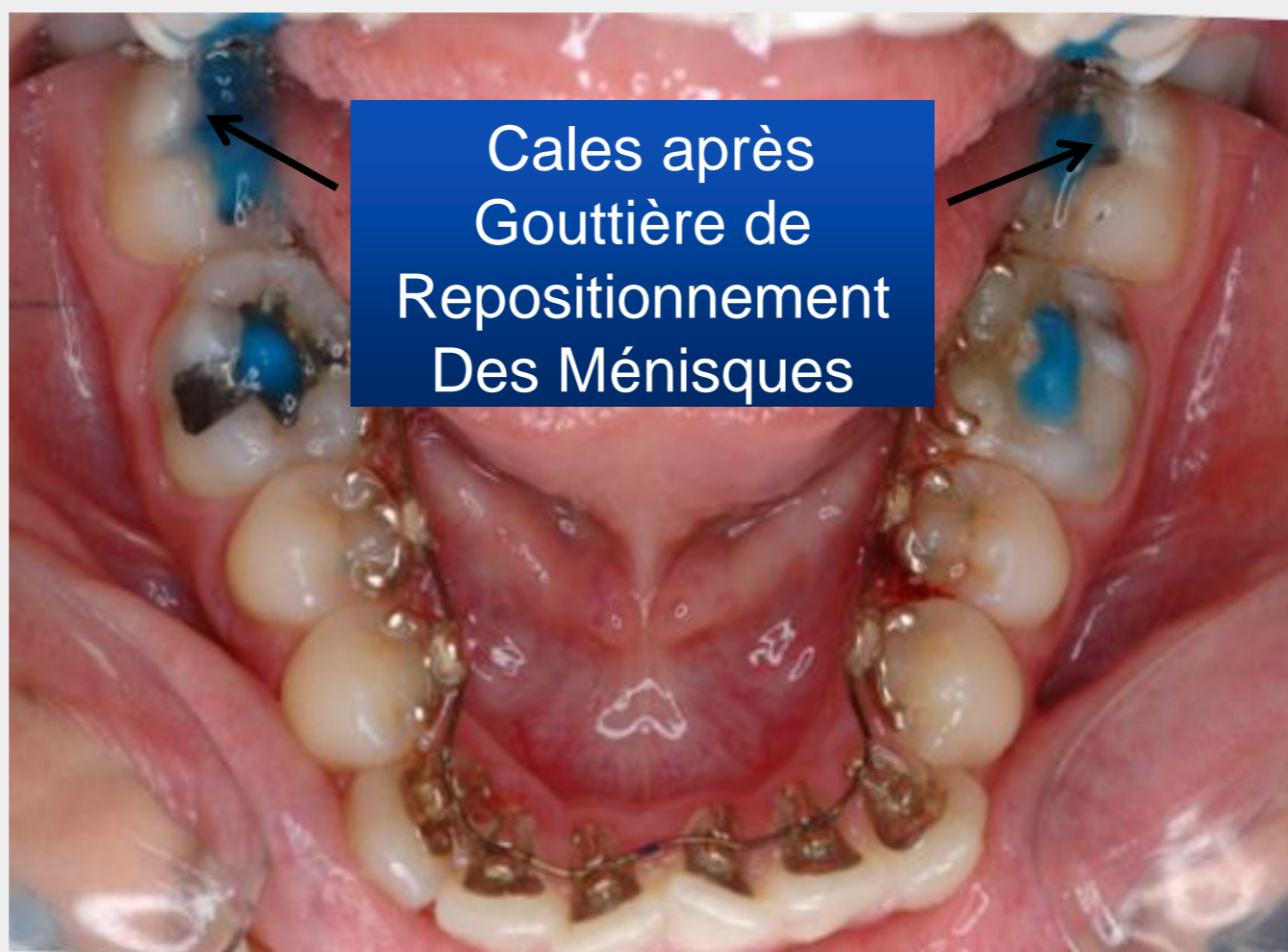

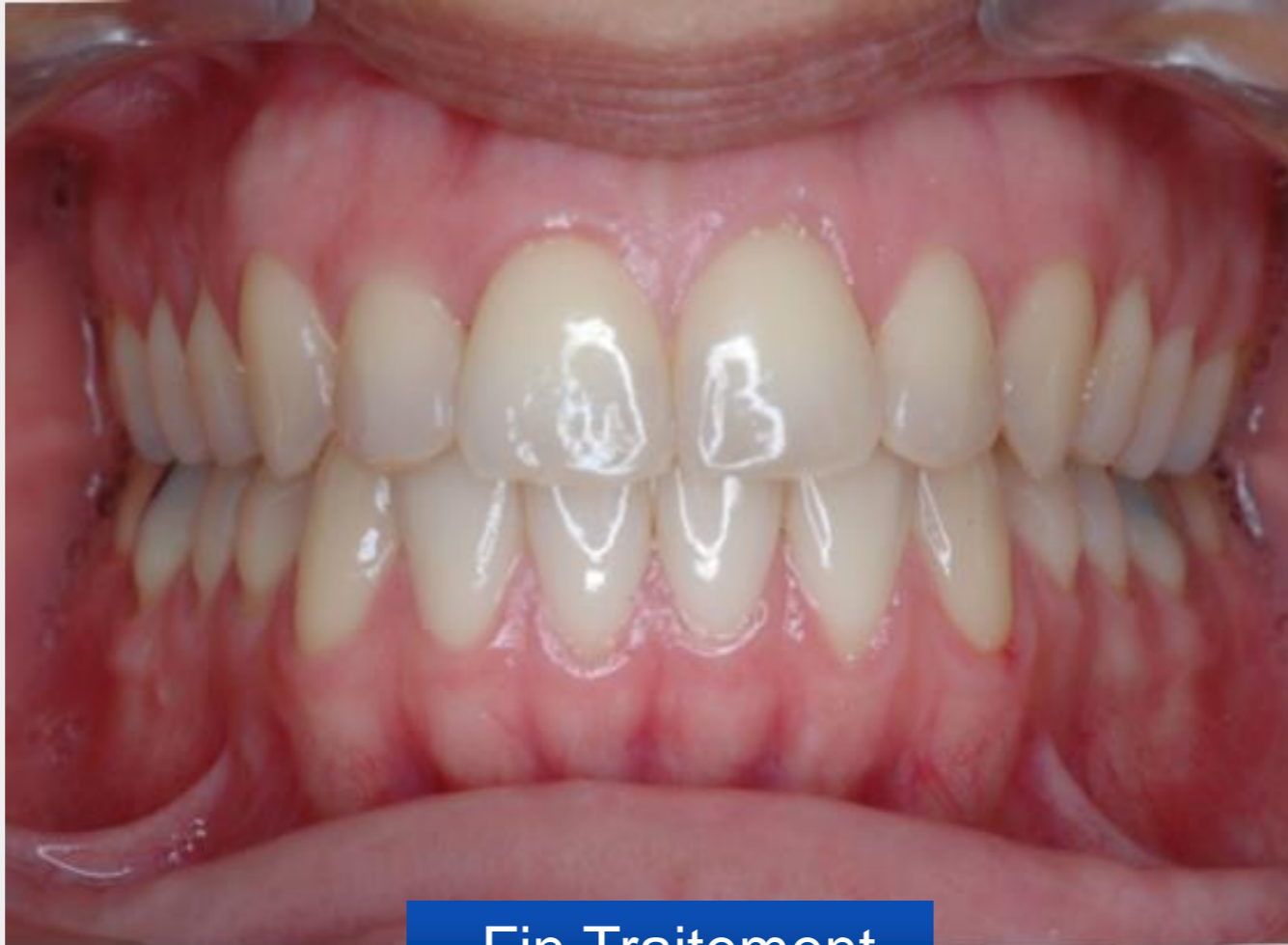

Fin Traitement



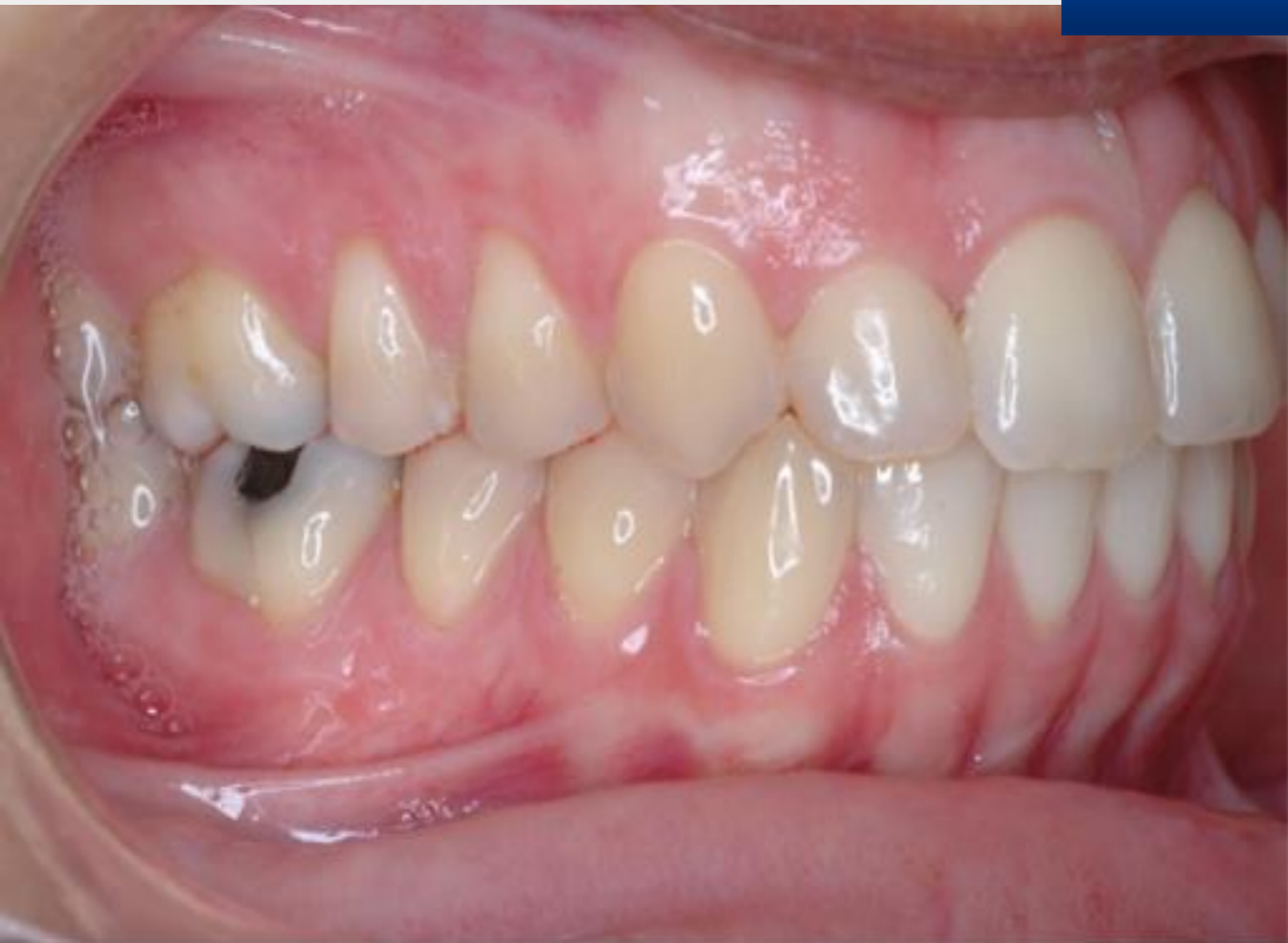

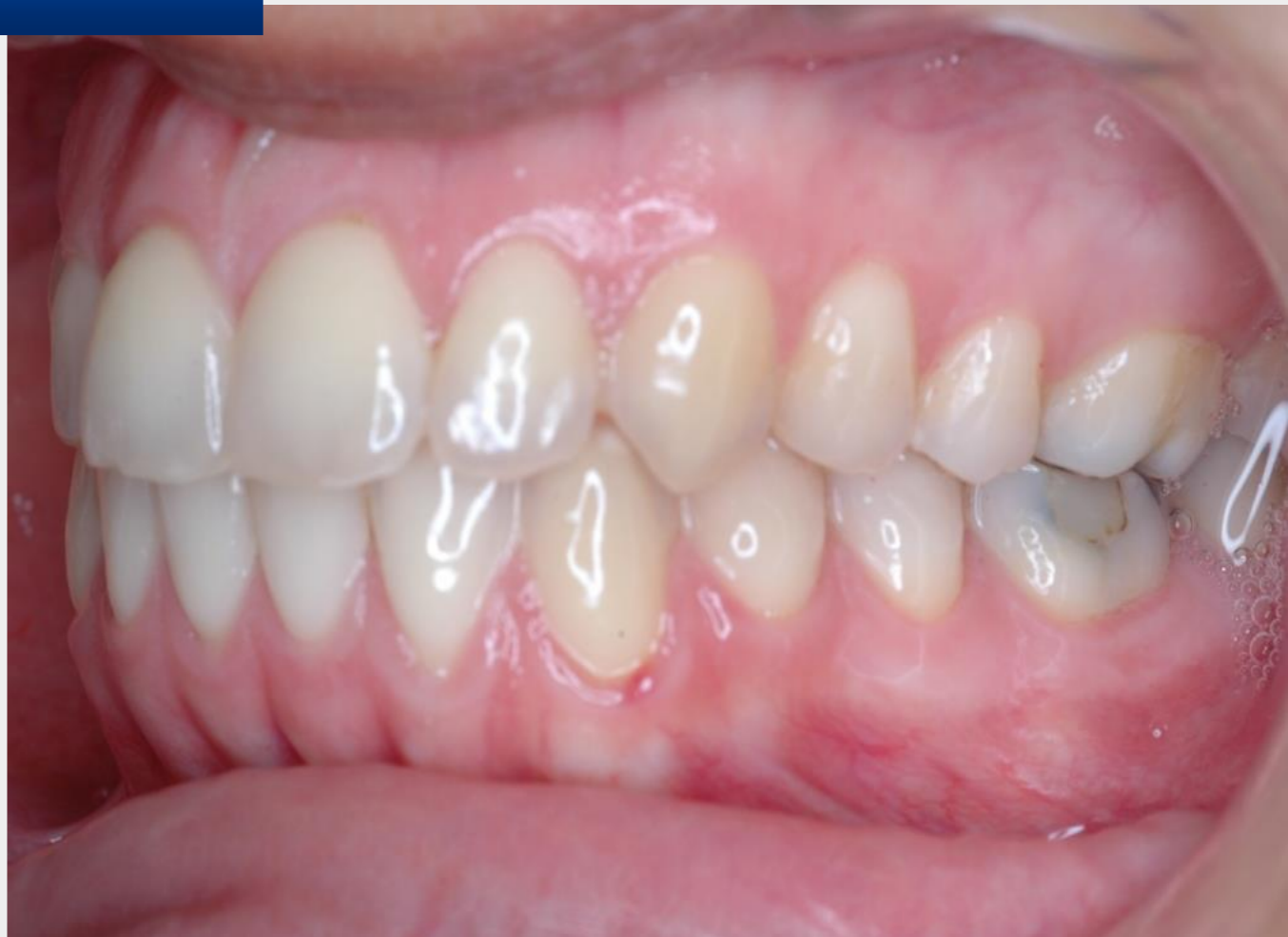

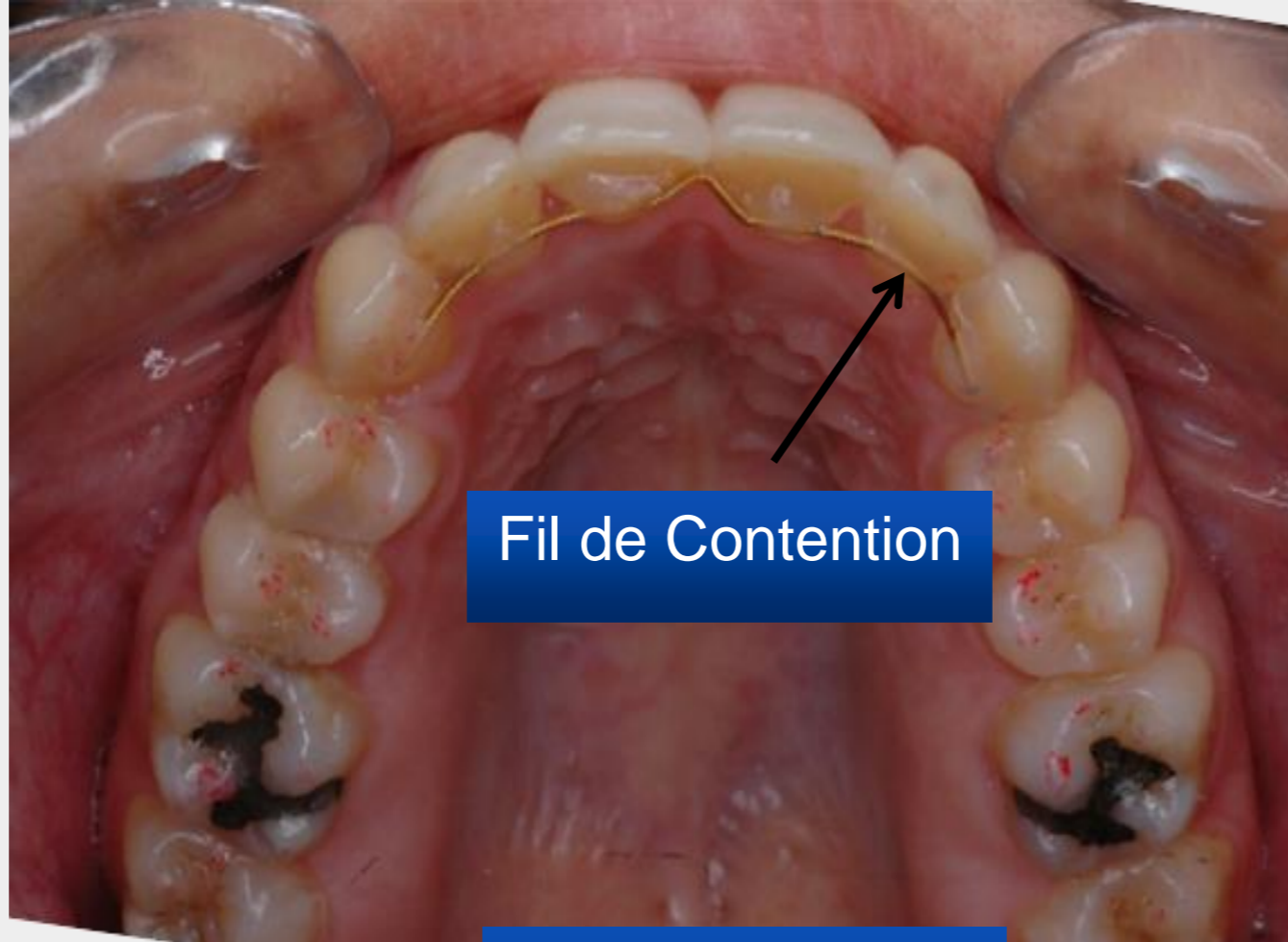

Fil de Contention

Fin Traitement







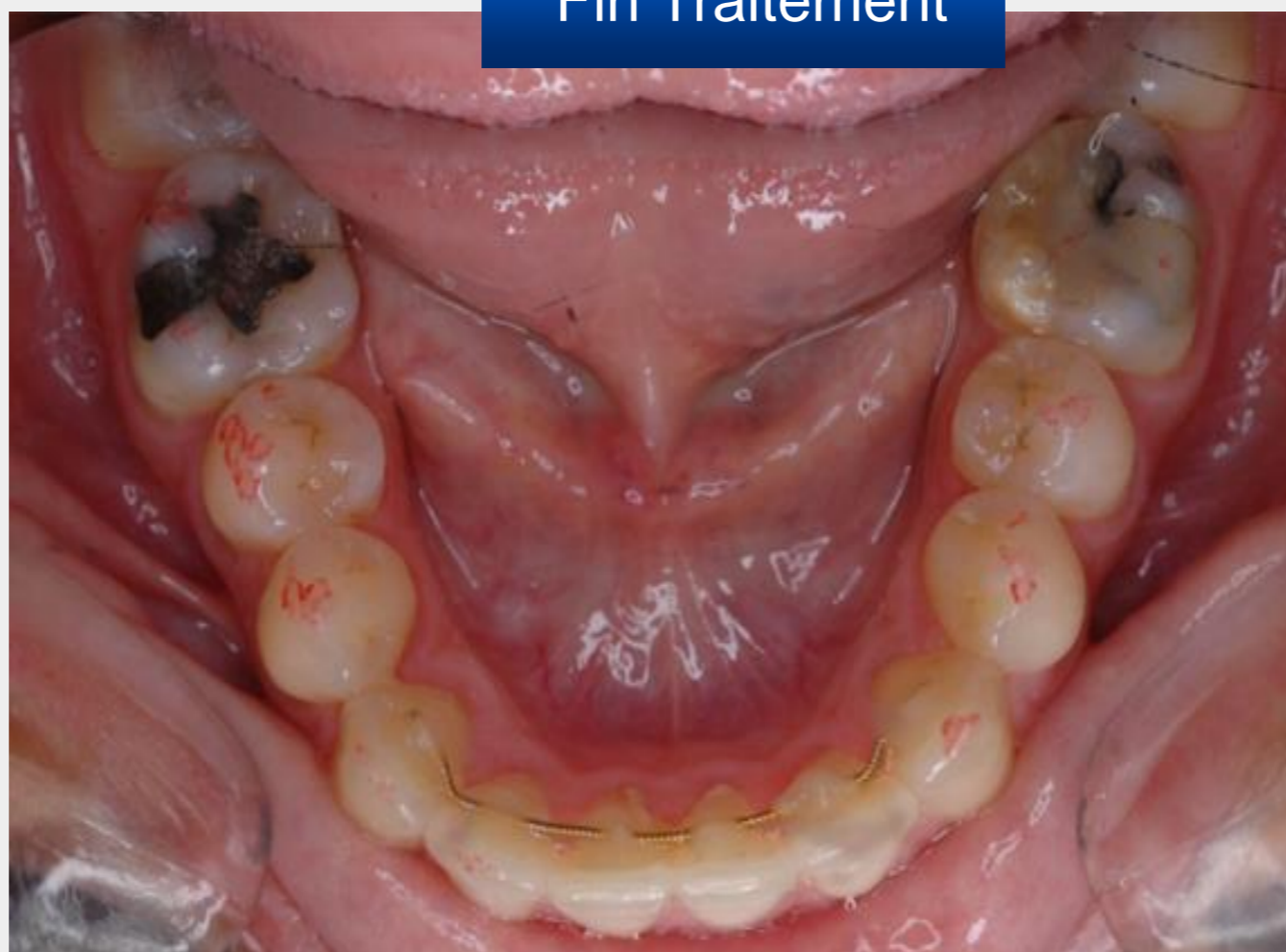

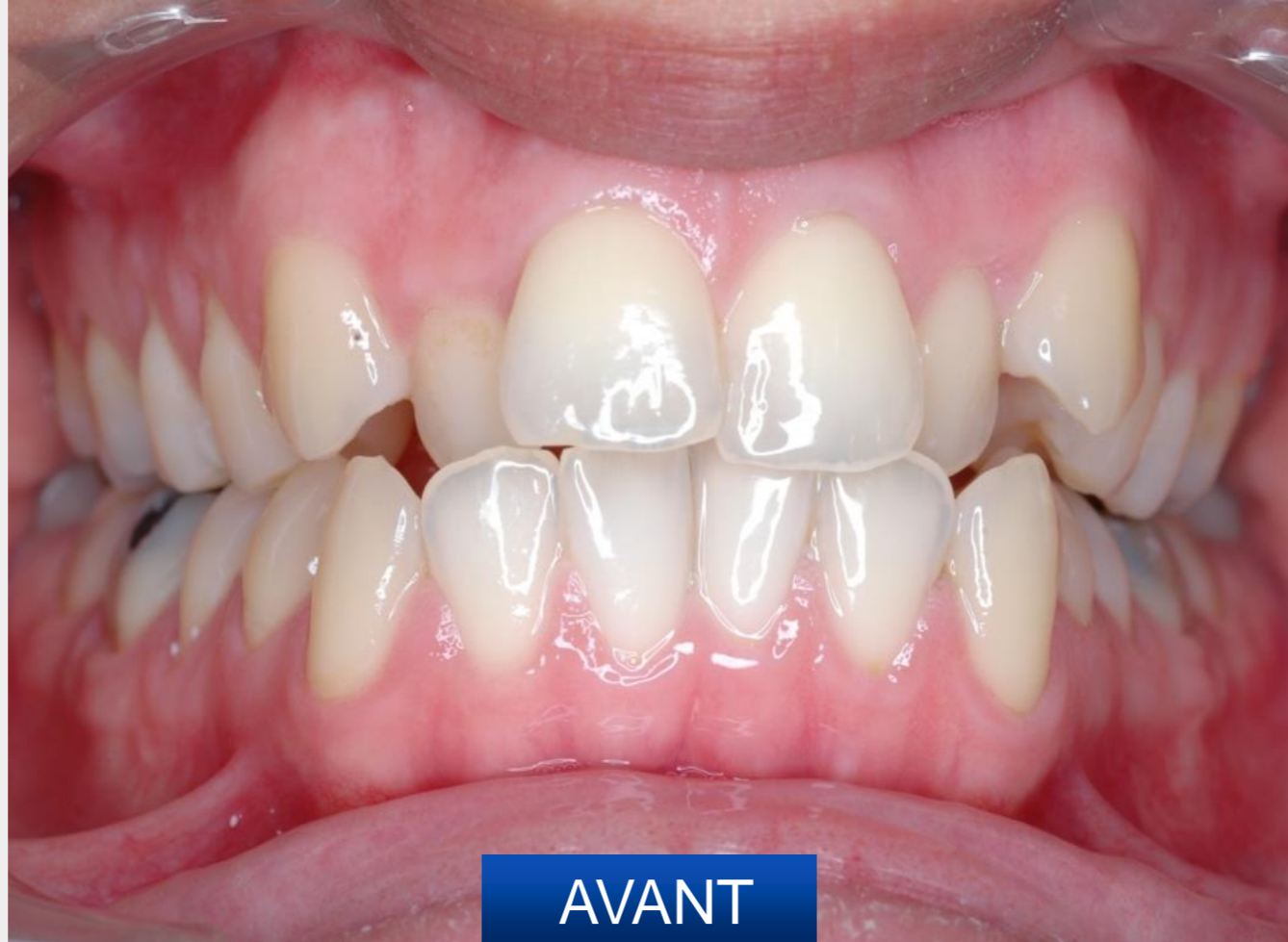

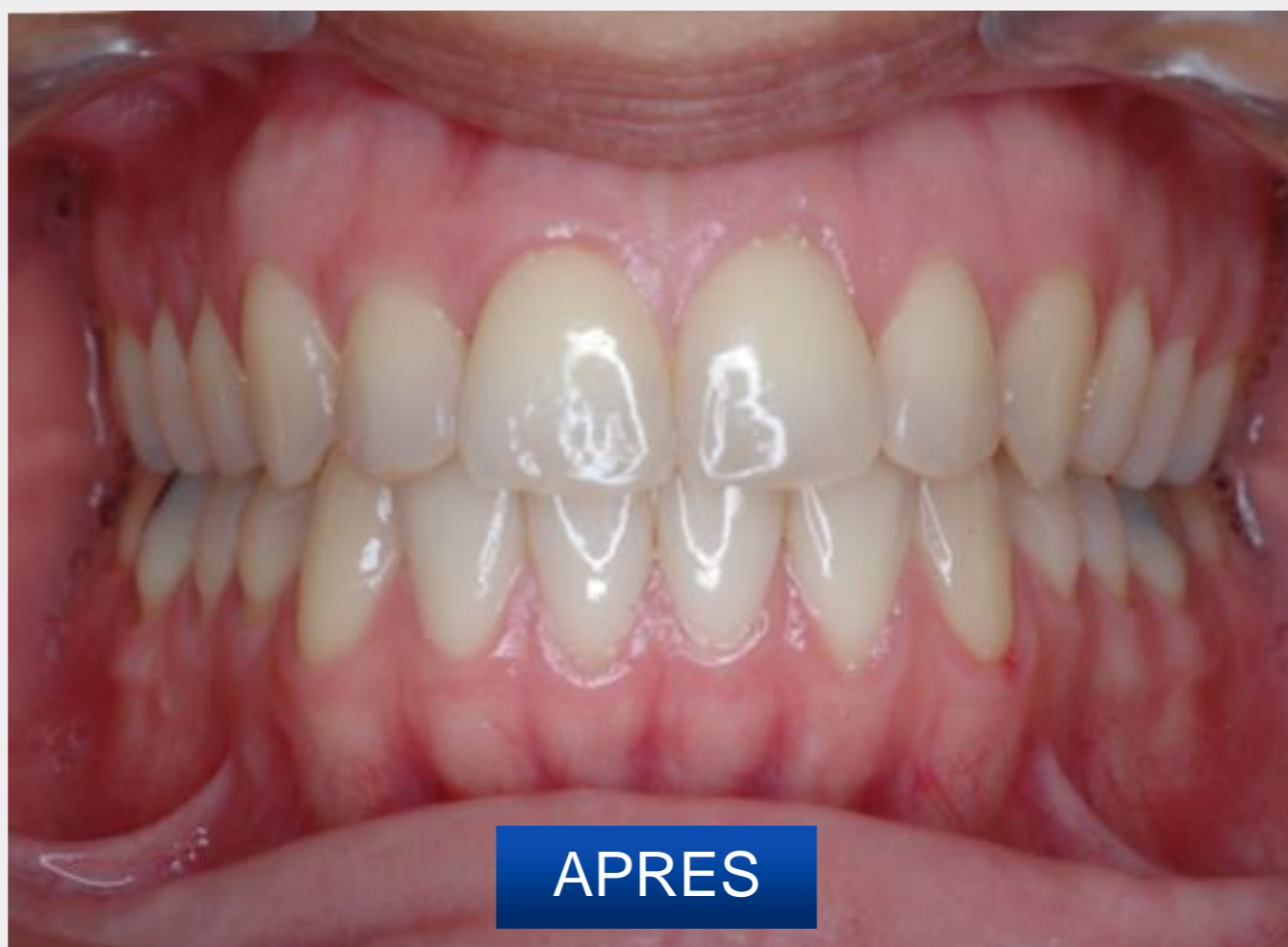

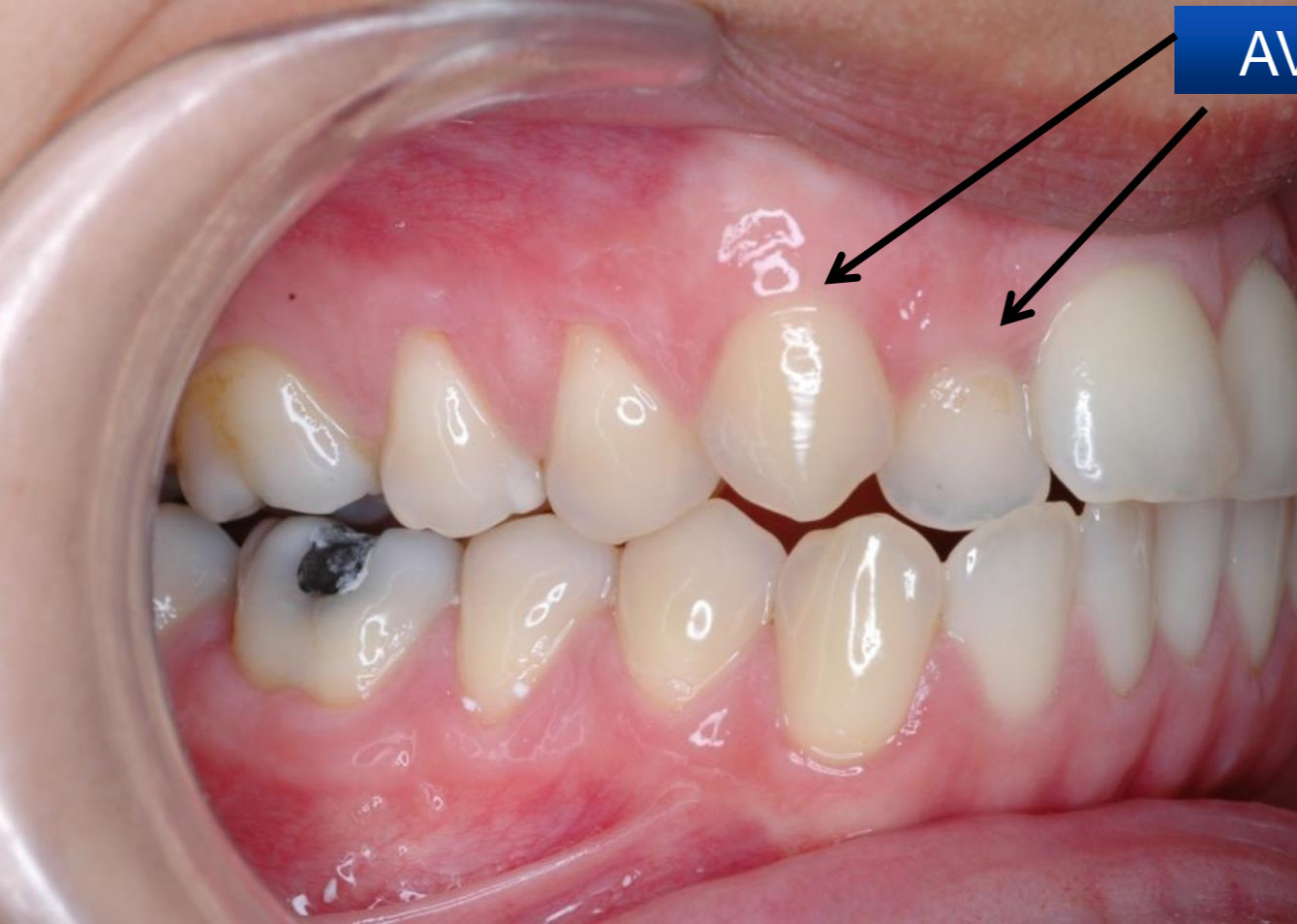

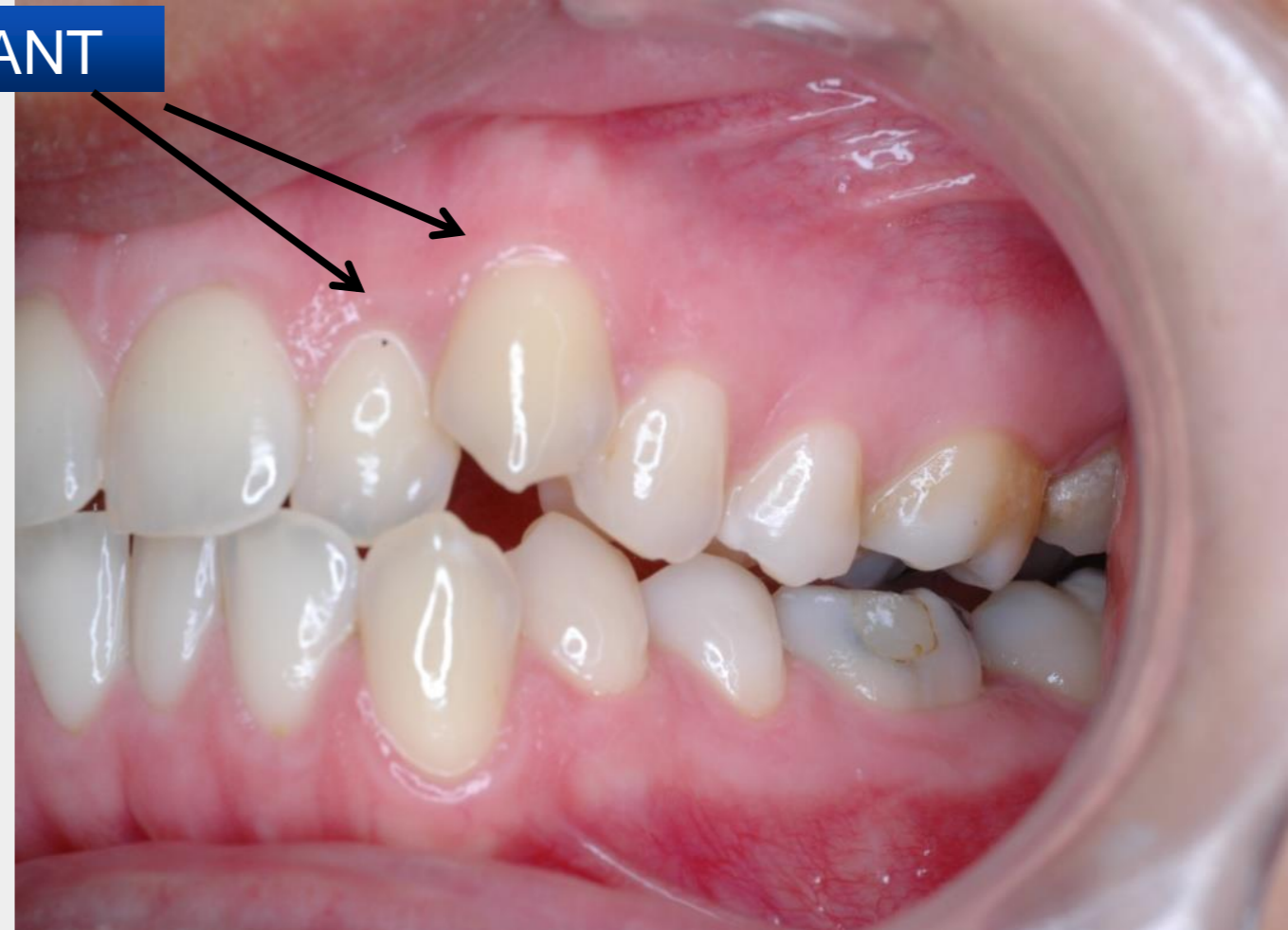

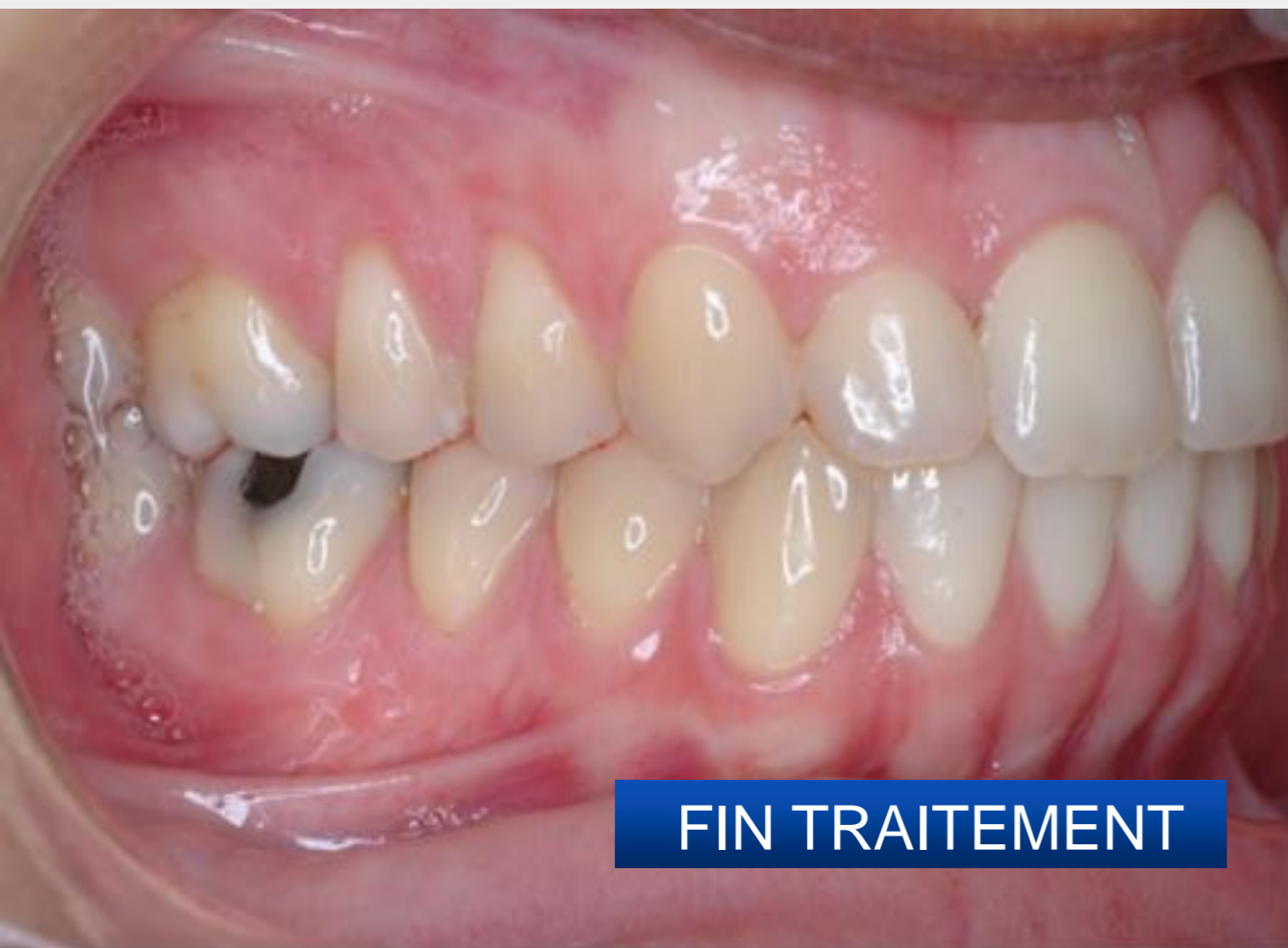

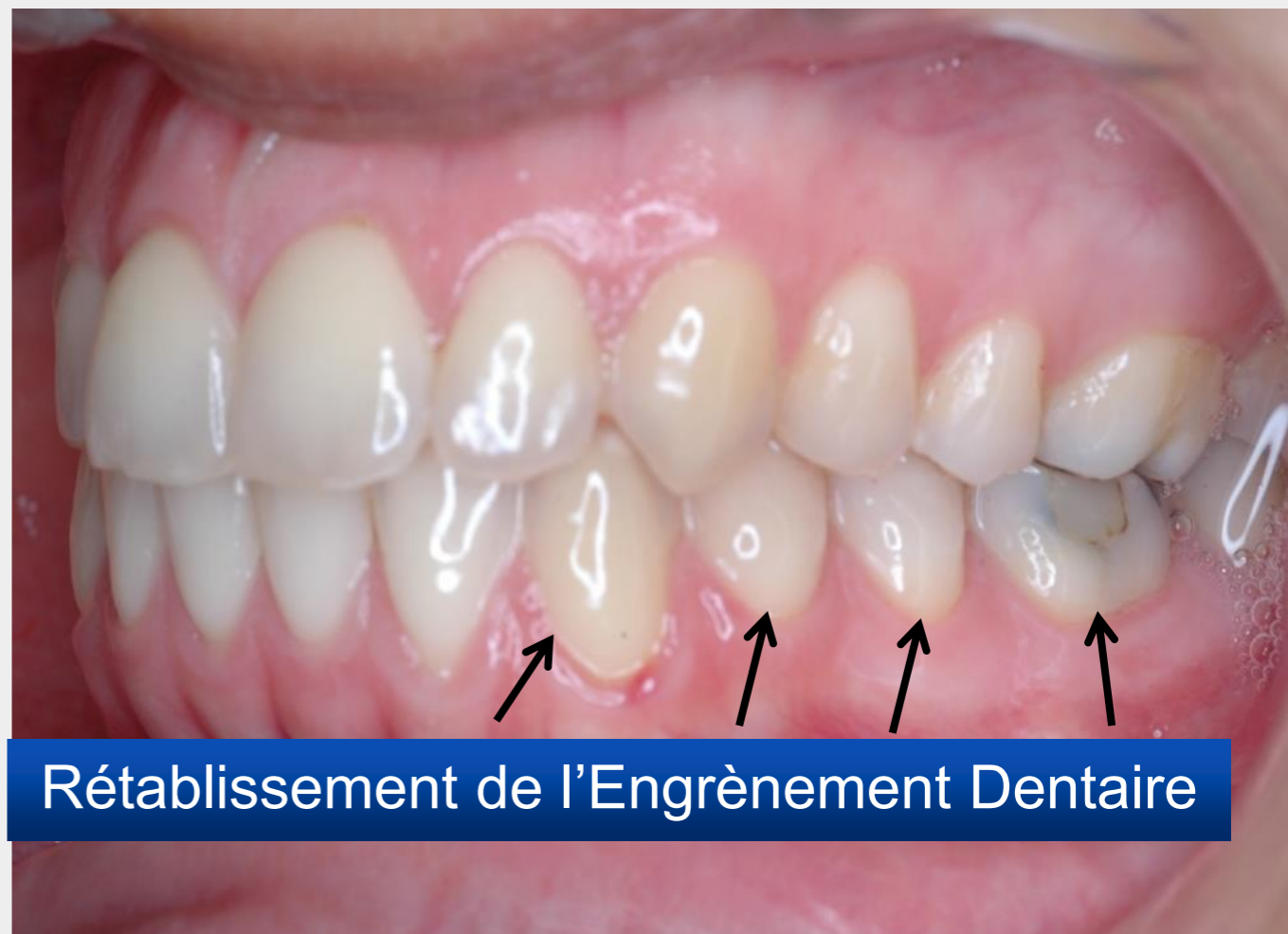

AVANT



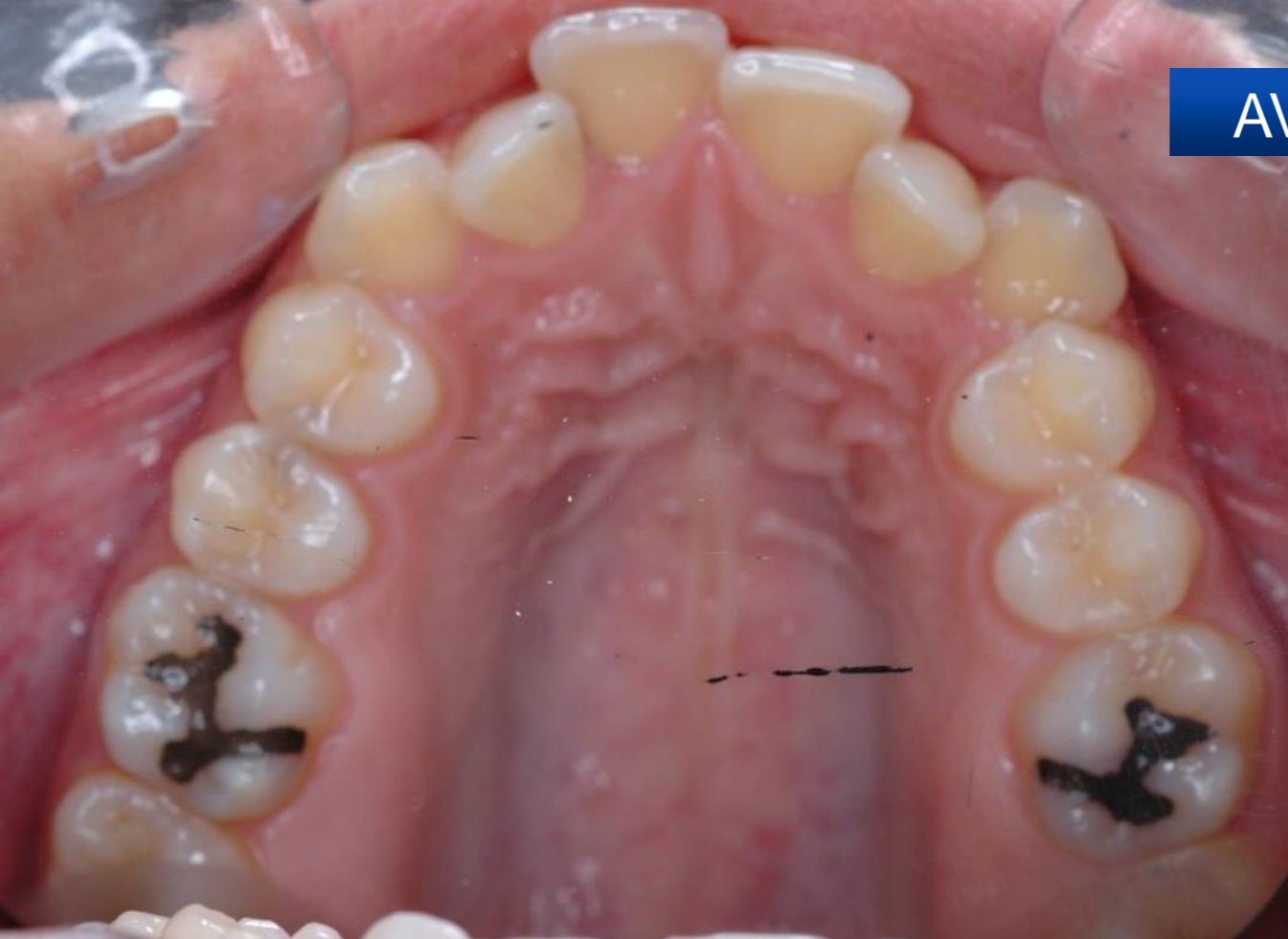

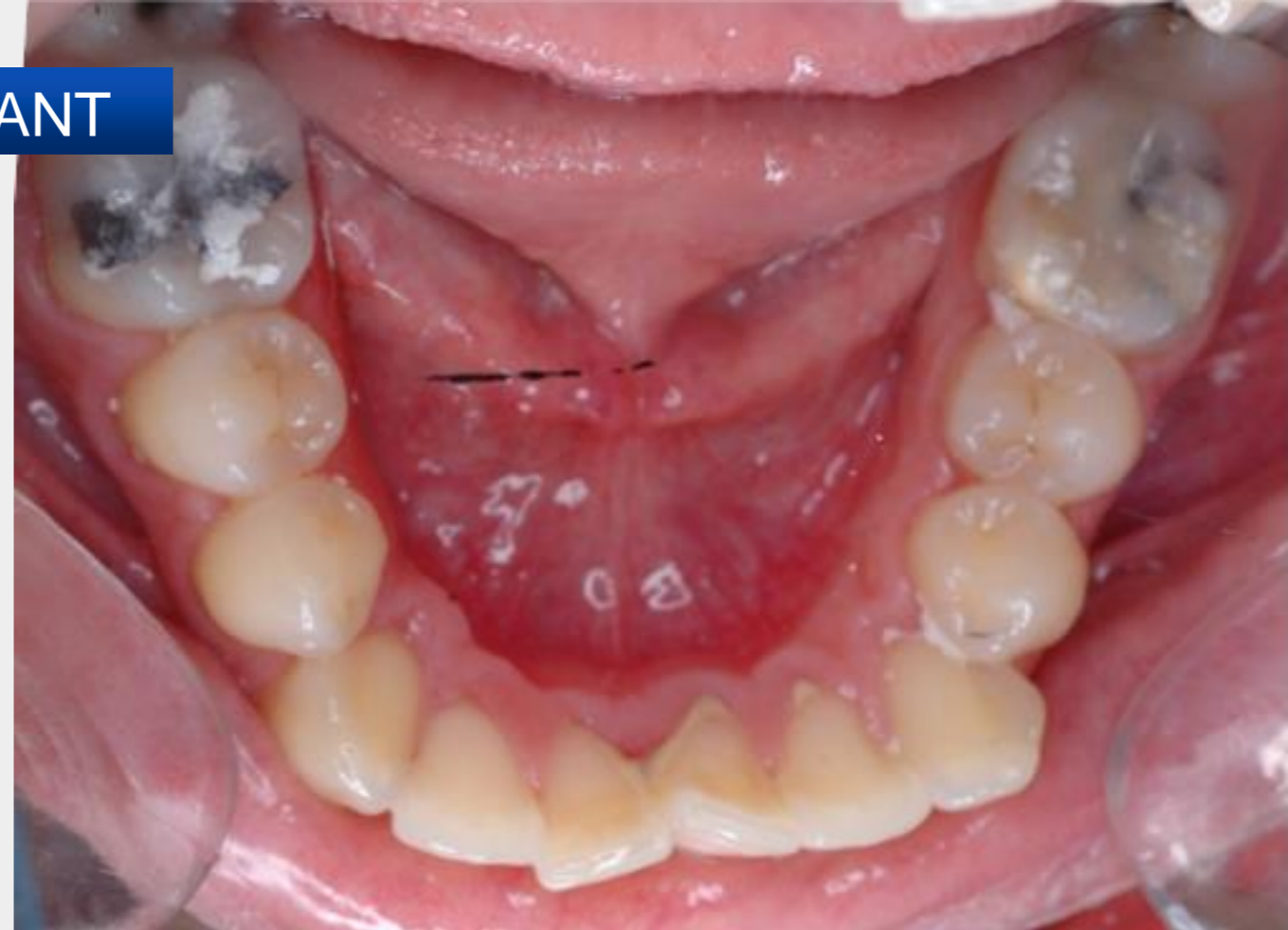

APRES

